# Spine

# Spine

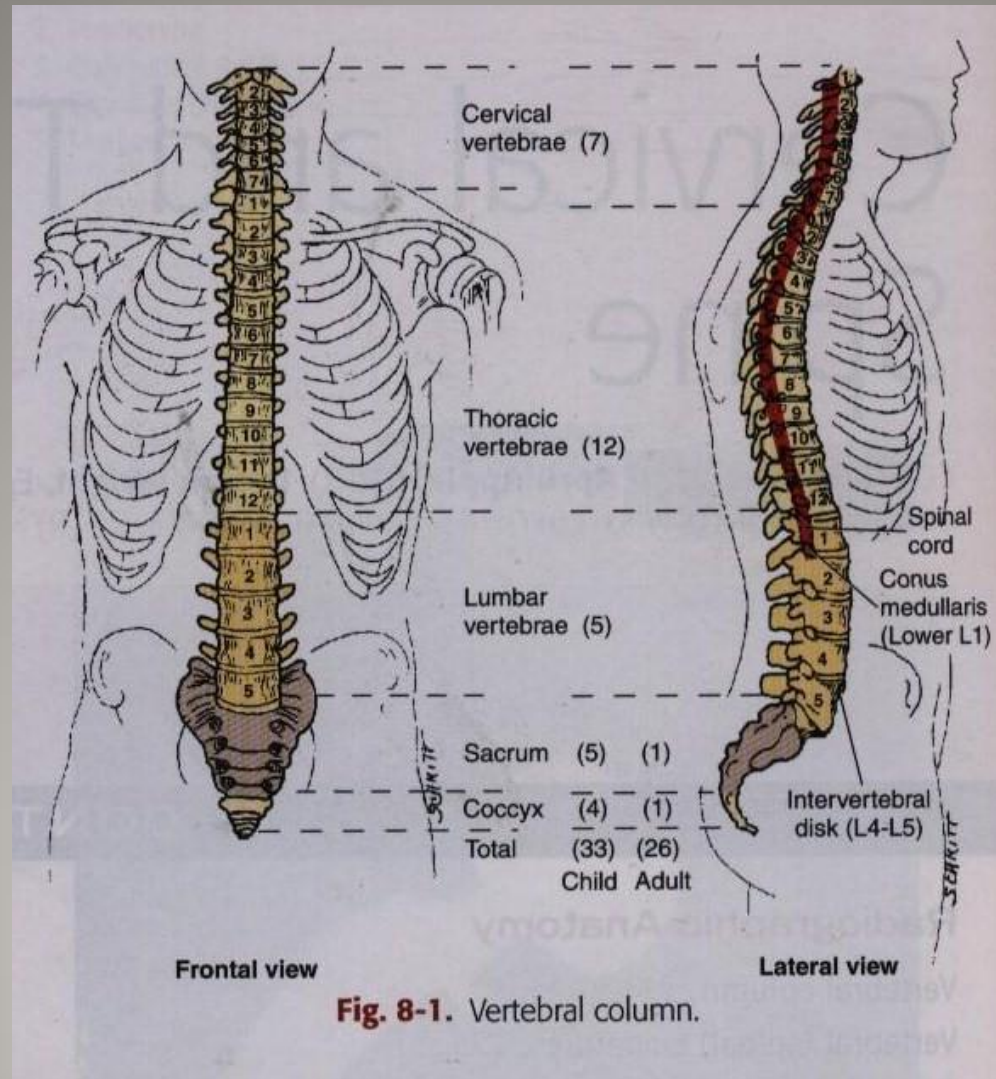

# Vertebral Column

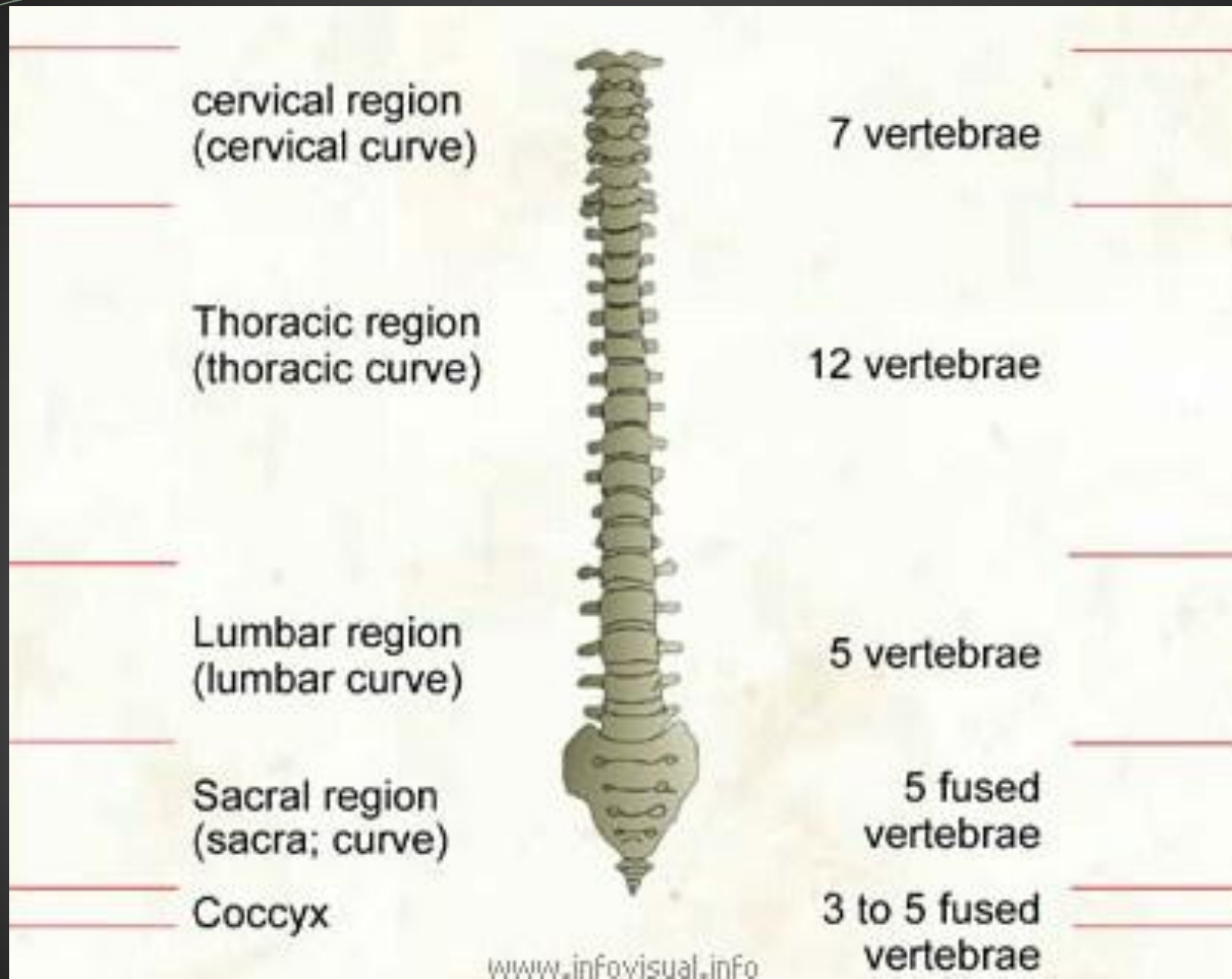

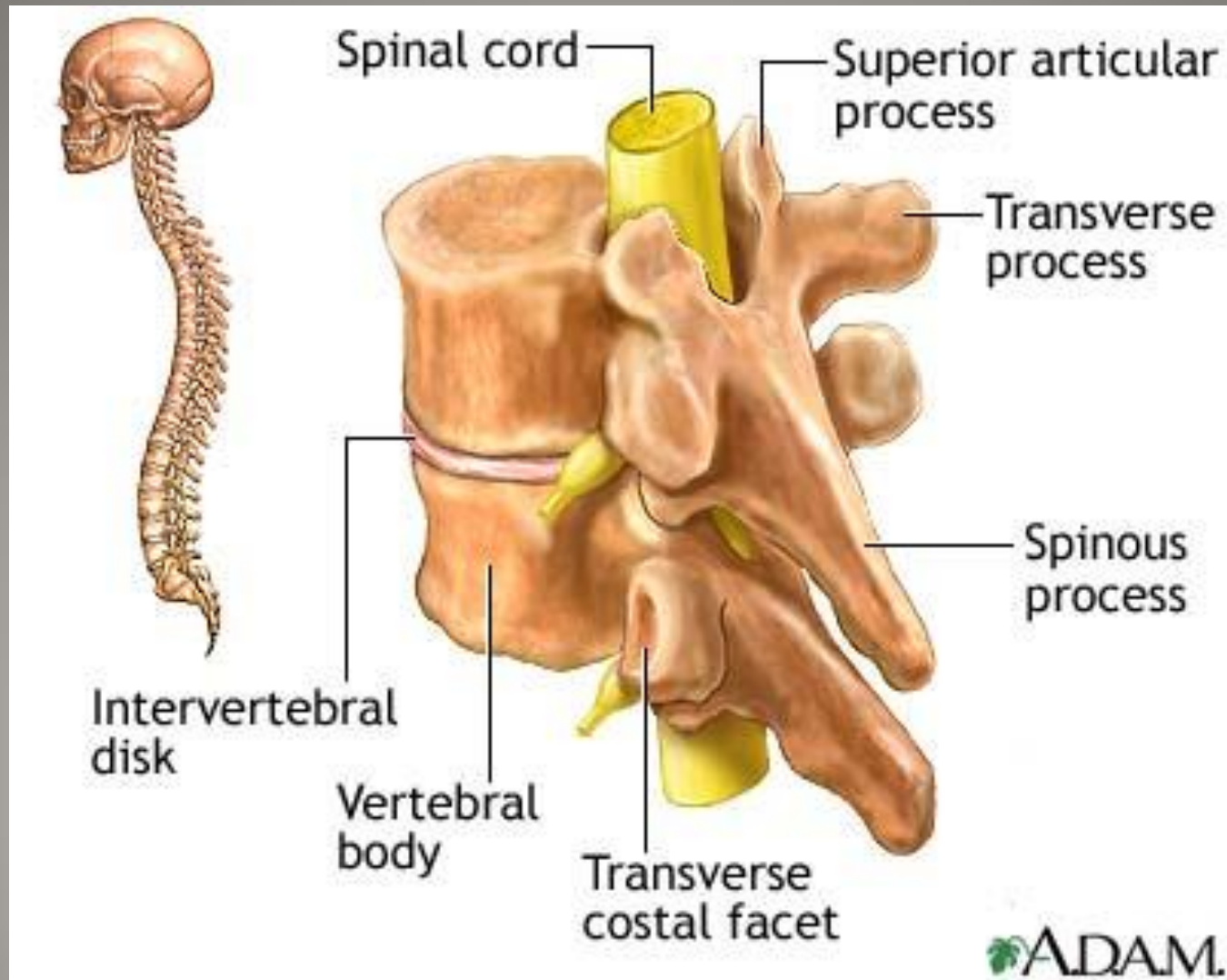

# Typical Vertebra Anatomy

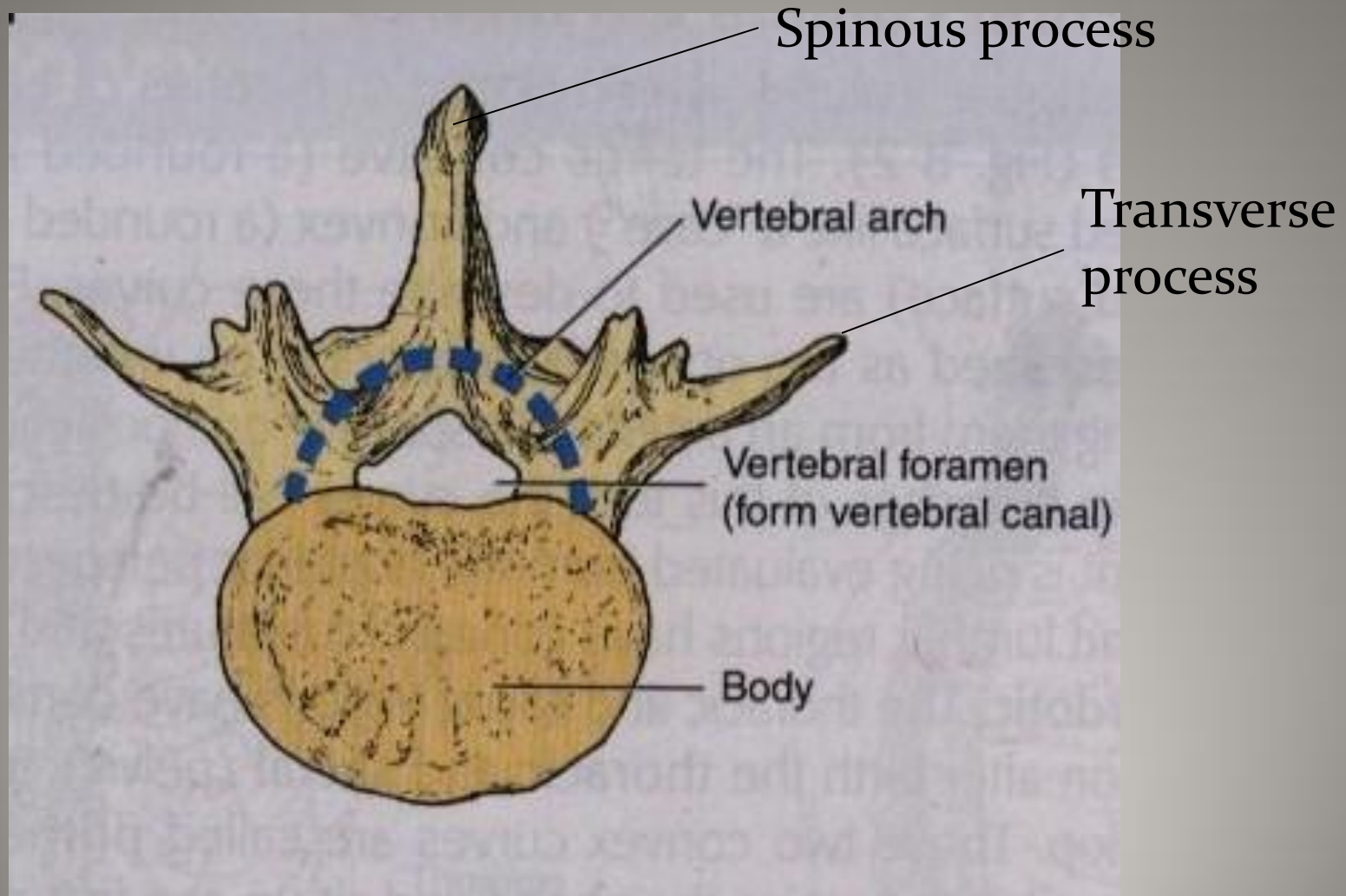

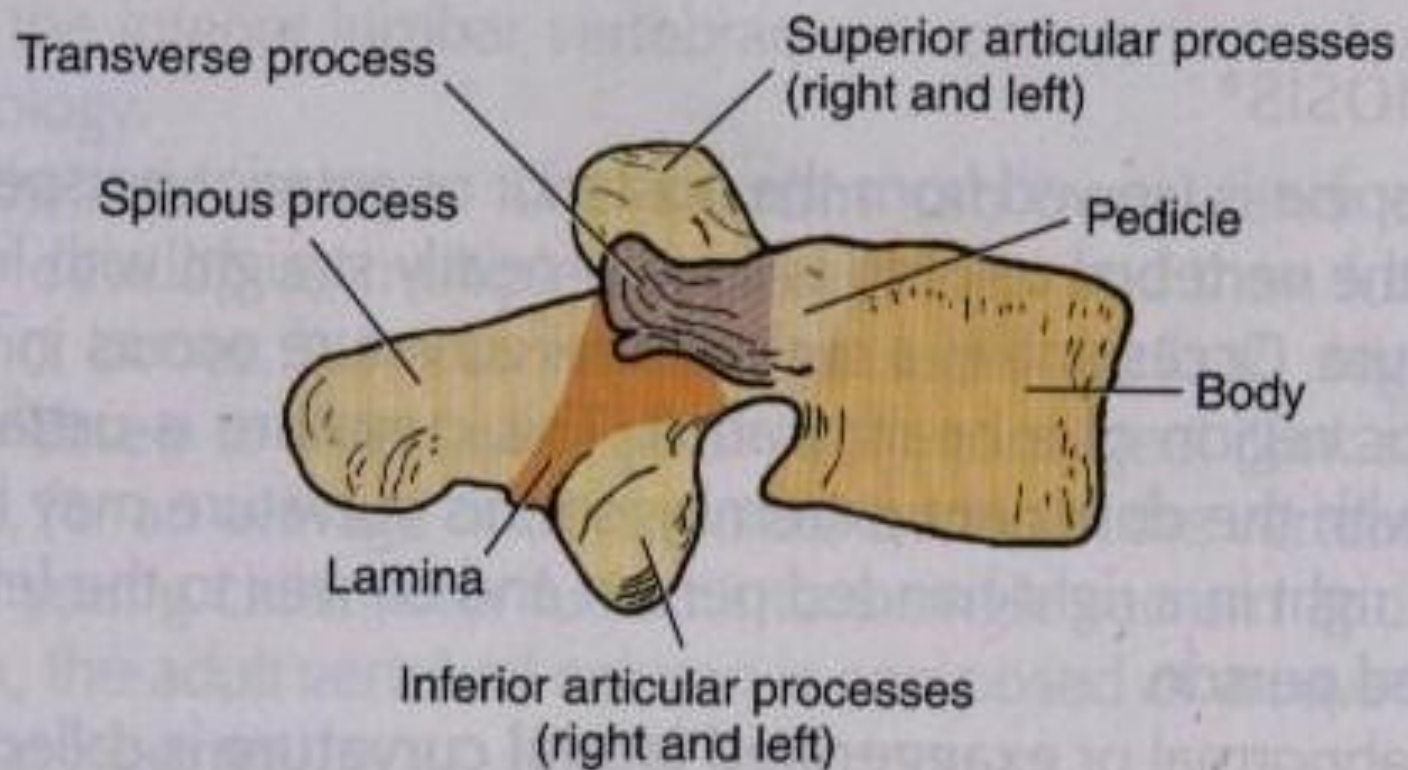

# Cervical Vertebrae

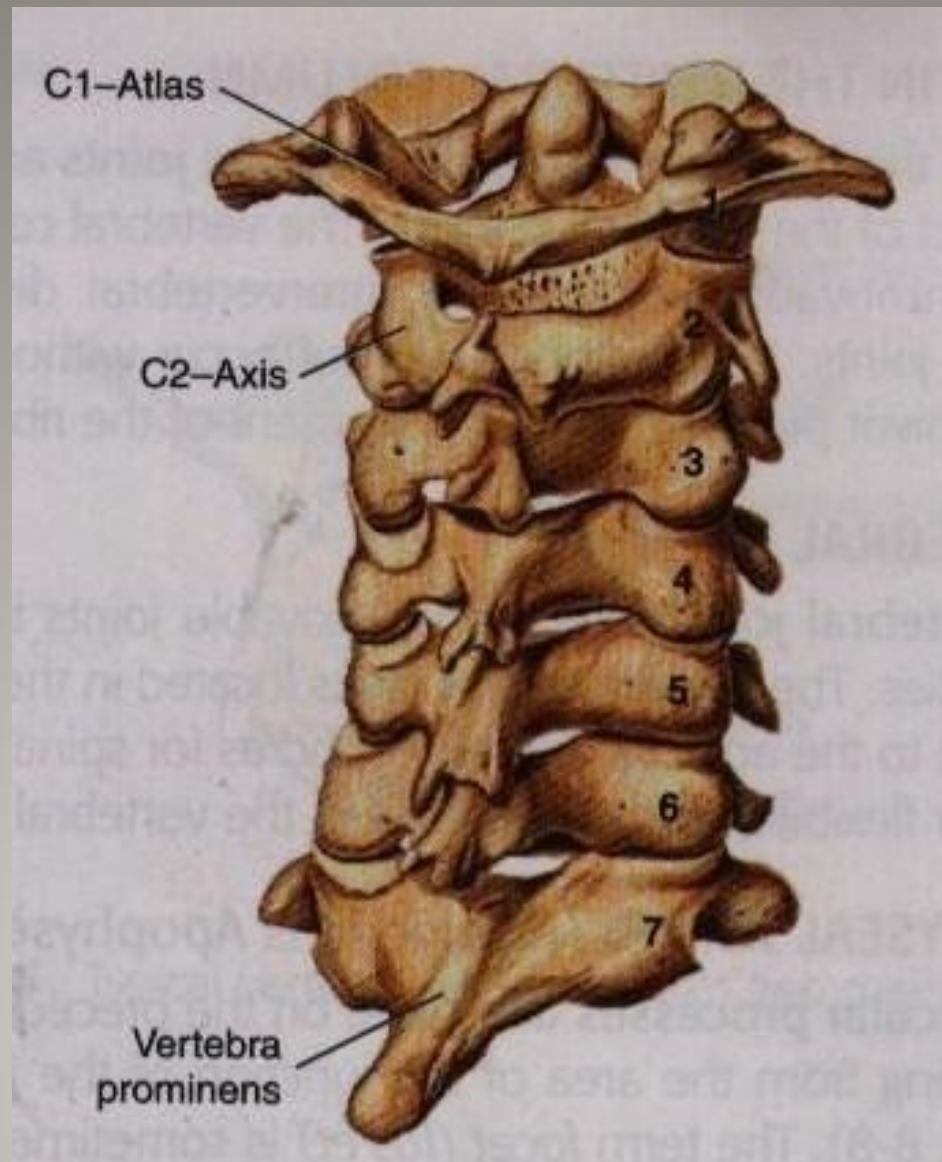

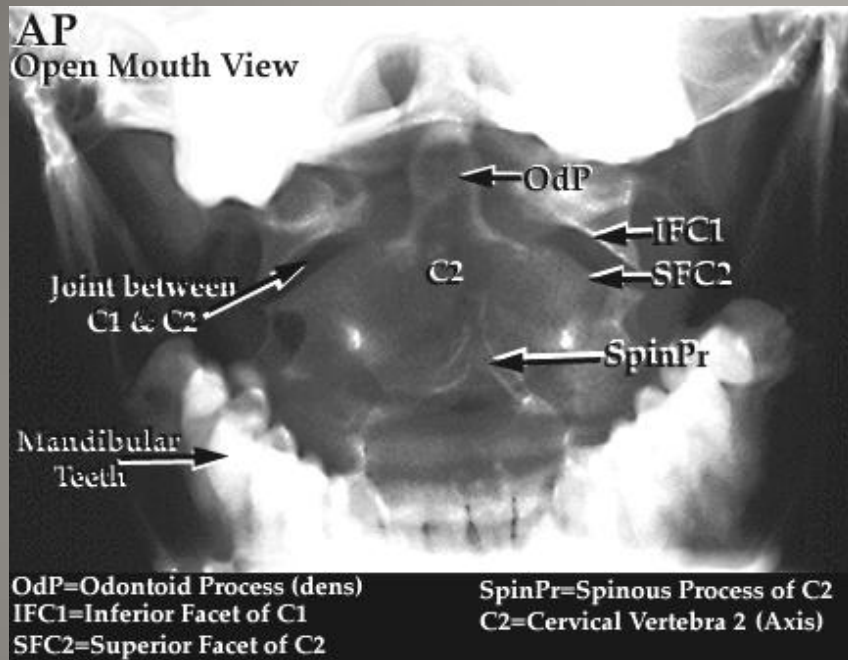

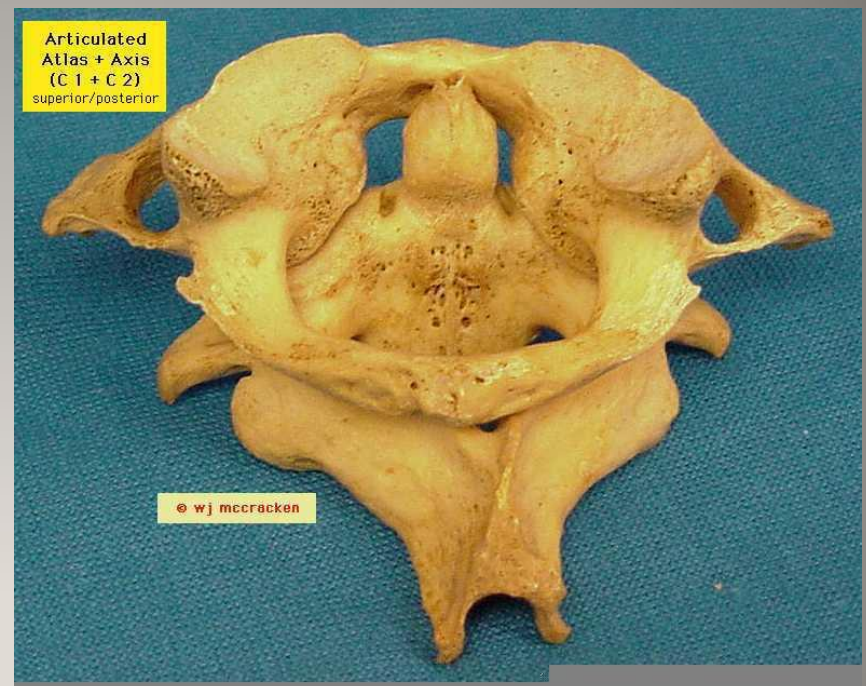

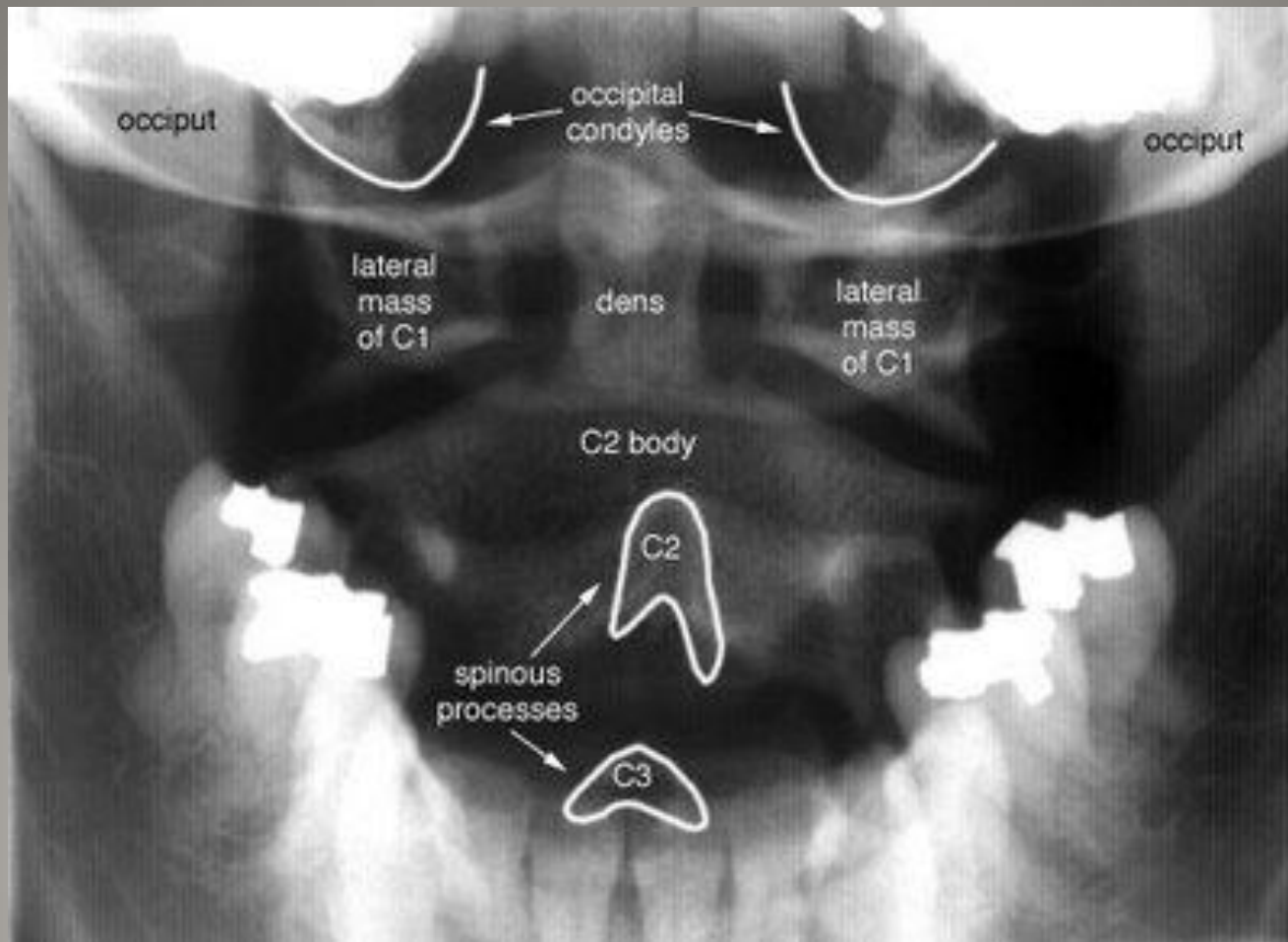

# Cervical Spine (Anteroposterior)



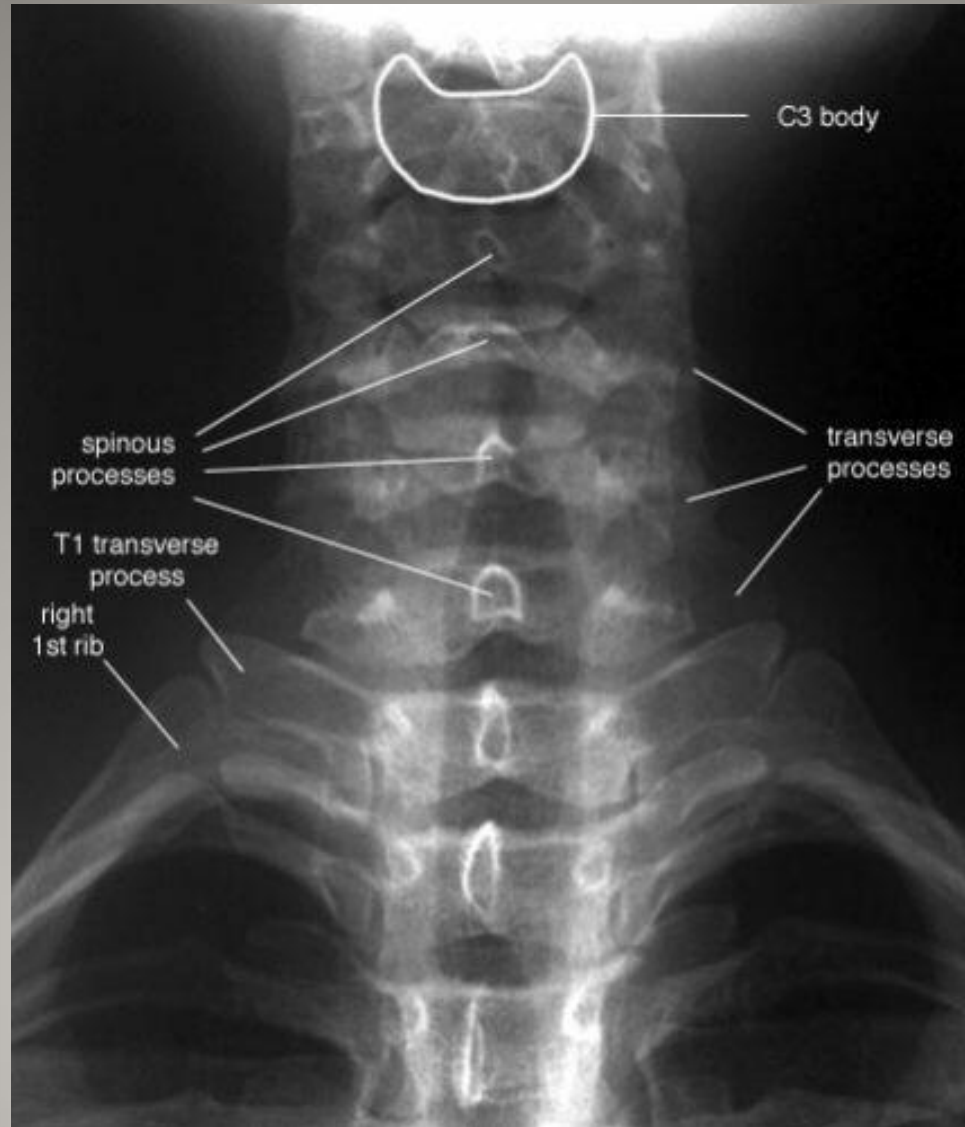

# Cervical Spine (Lateral)

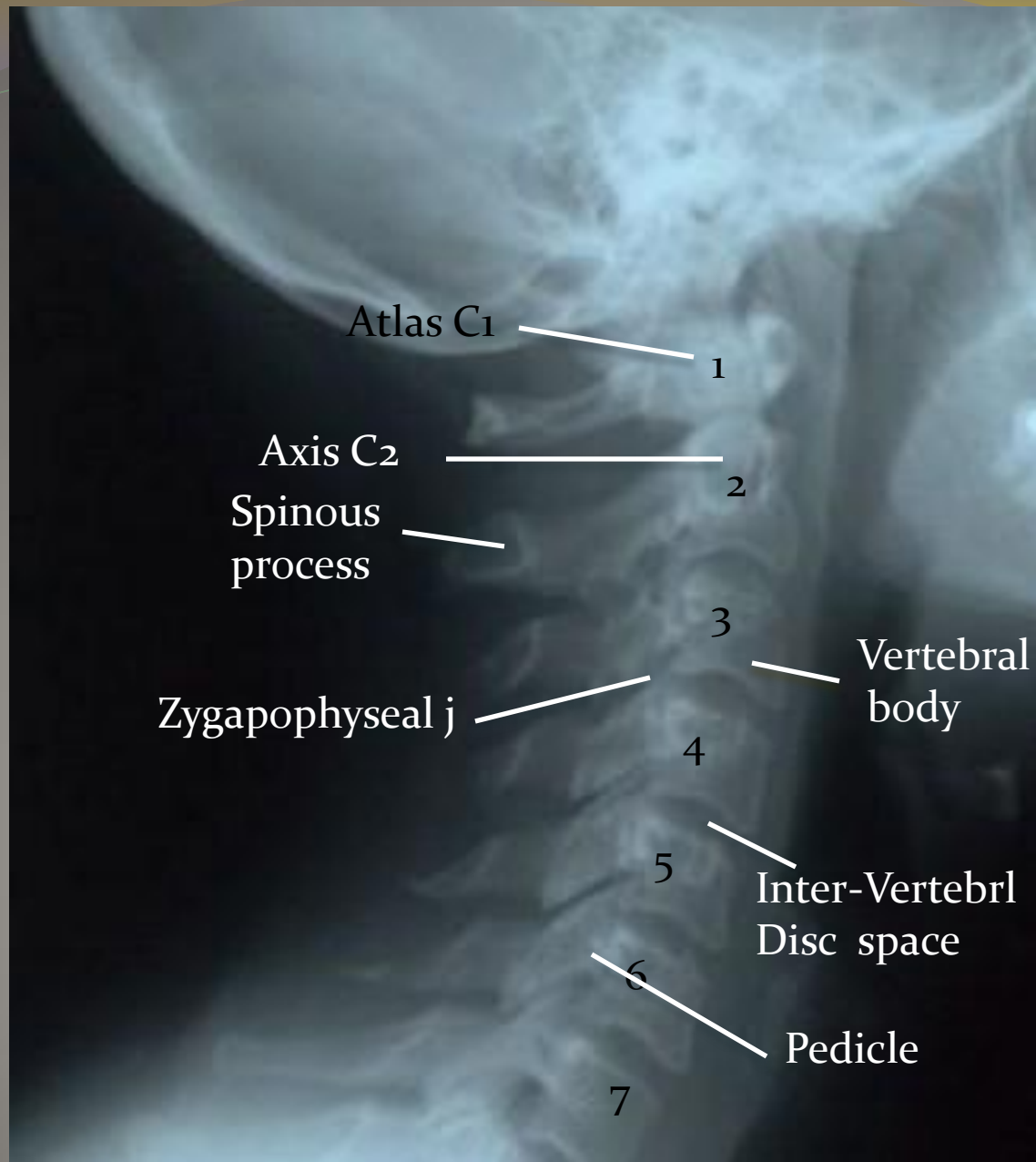

# Thoracic Vertebrae

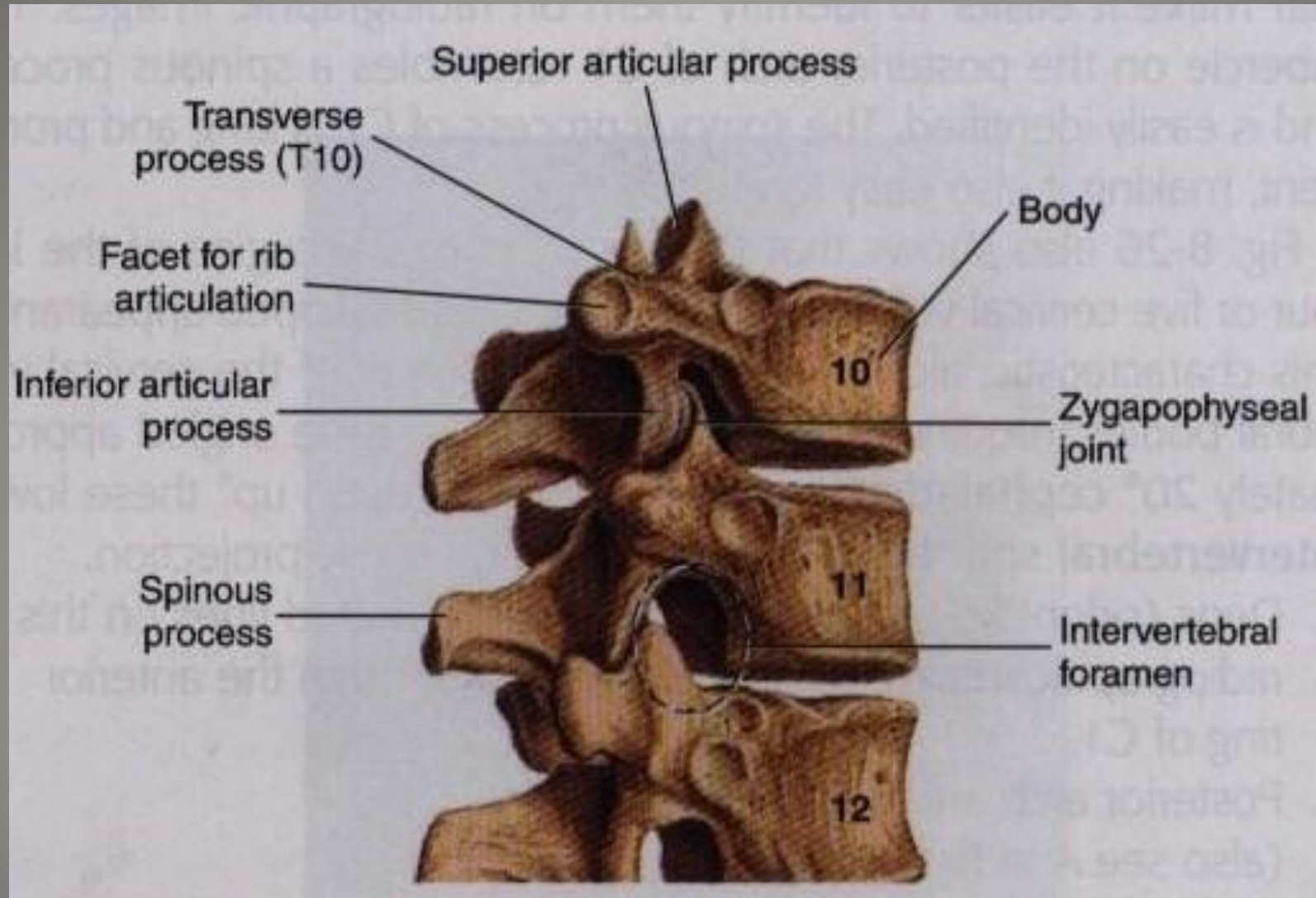

# AP T SPINE

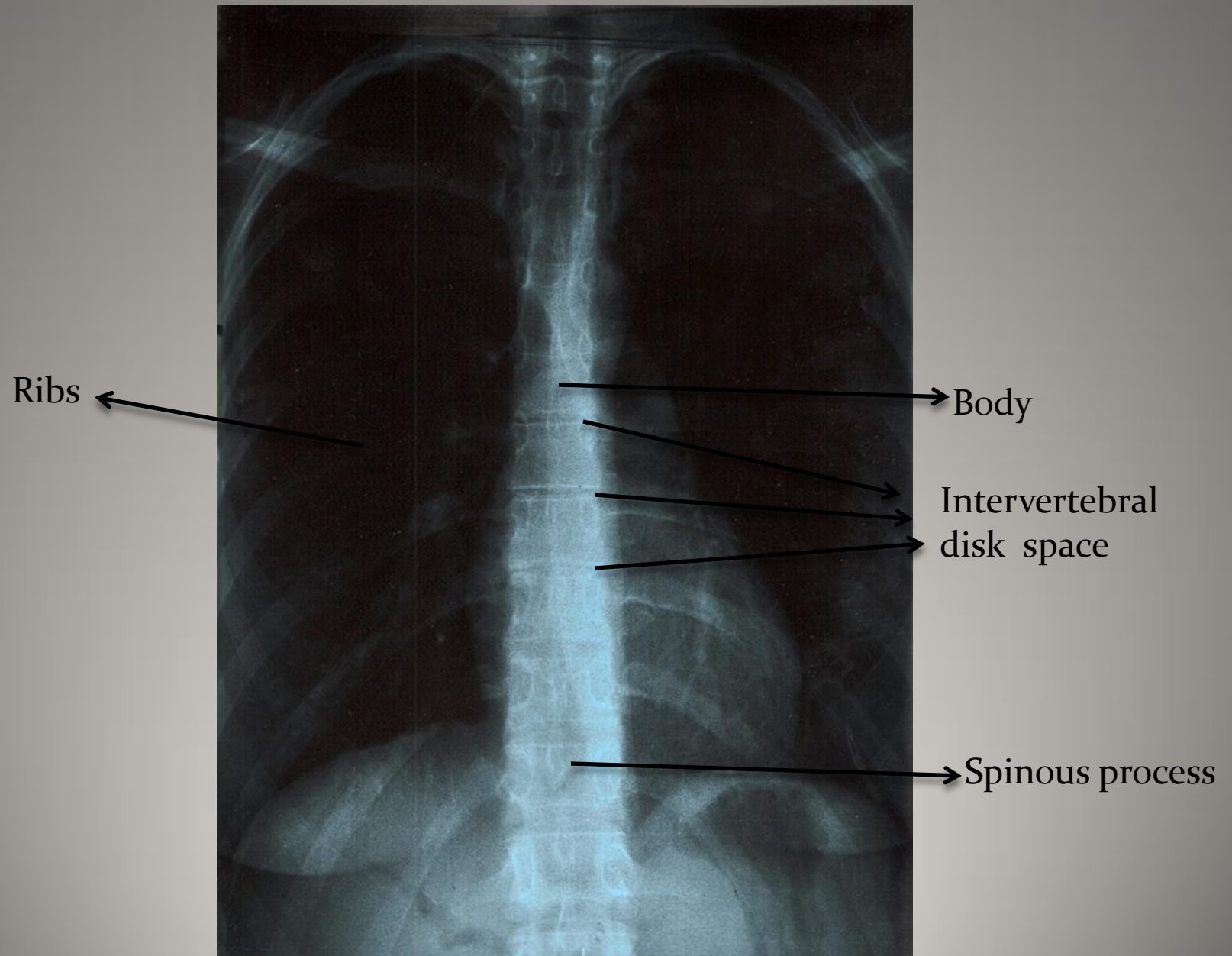

# Lumbar Spine

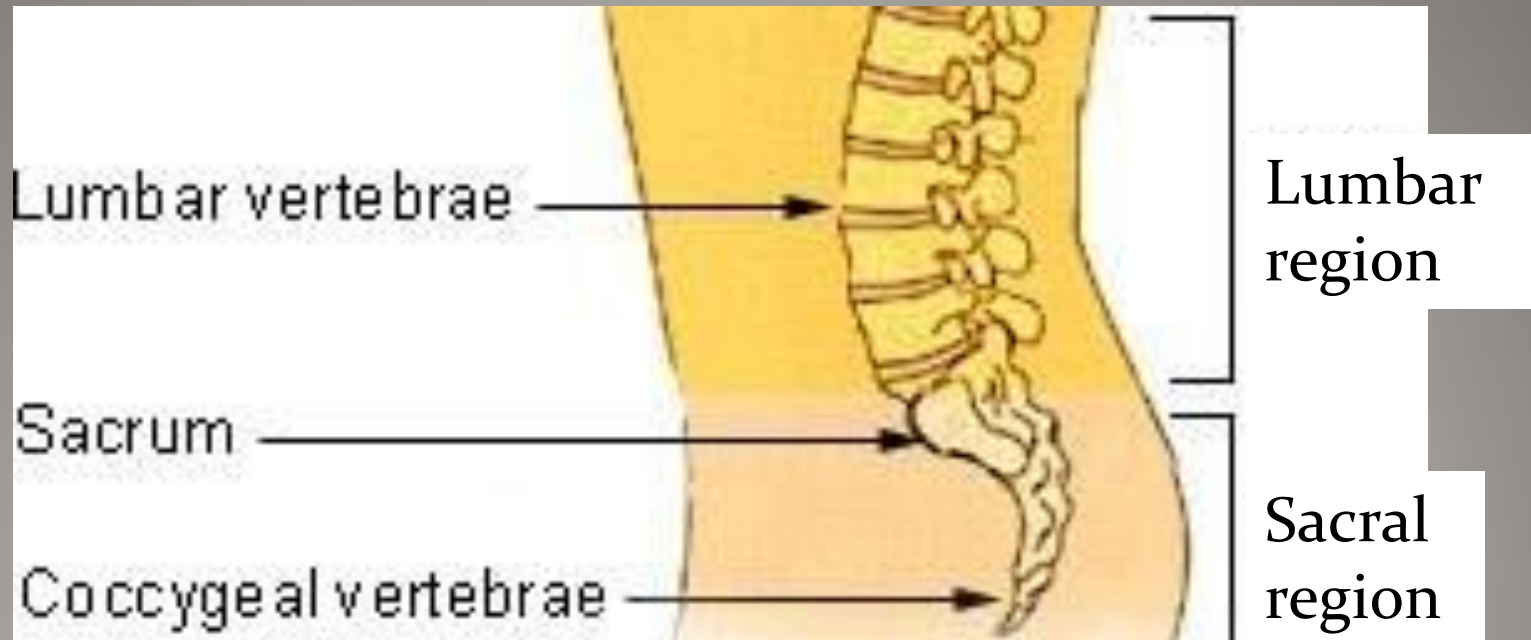

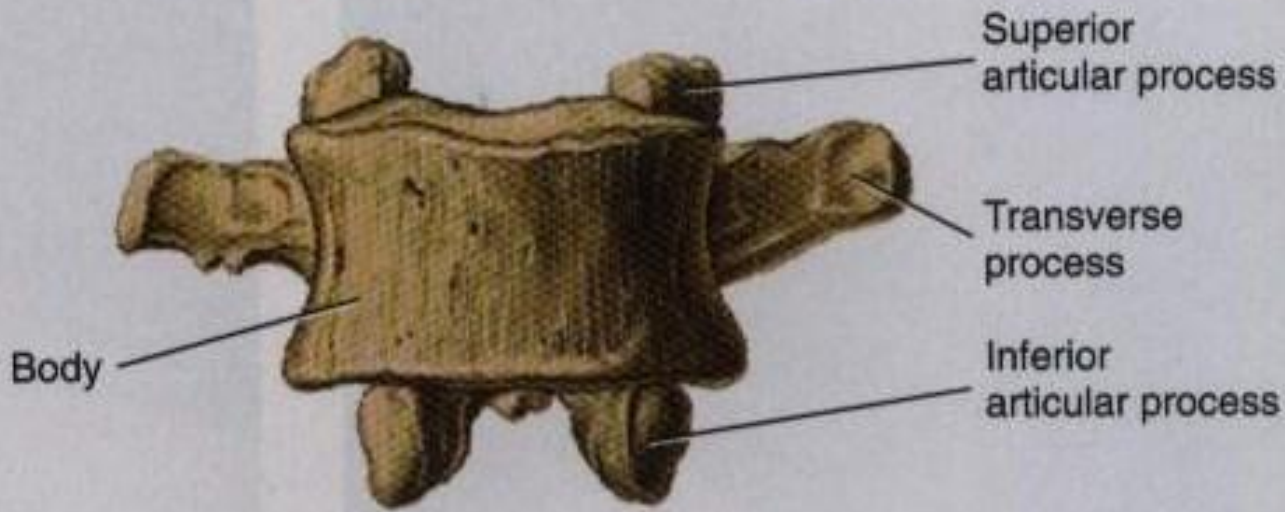

**Anterior view**

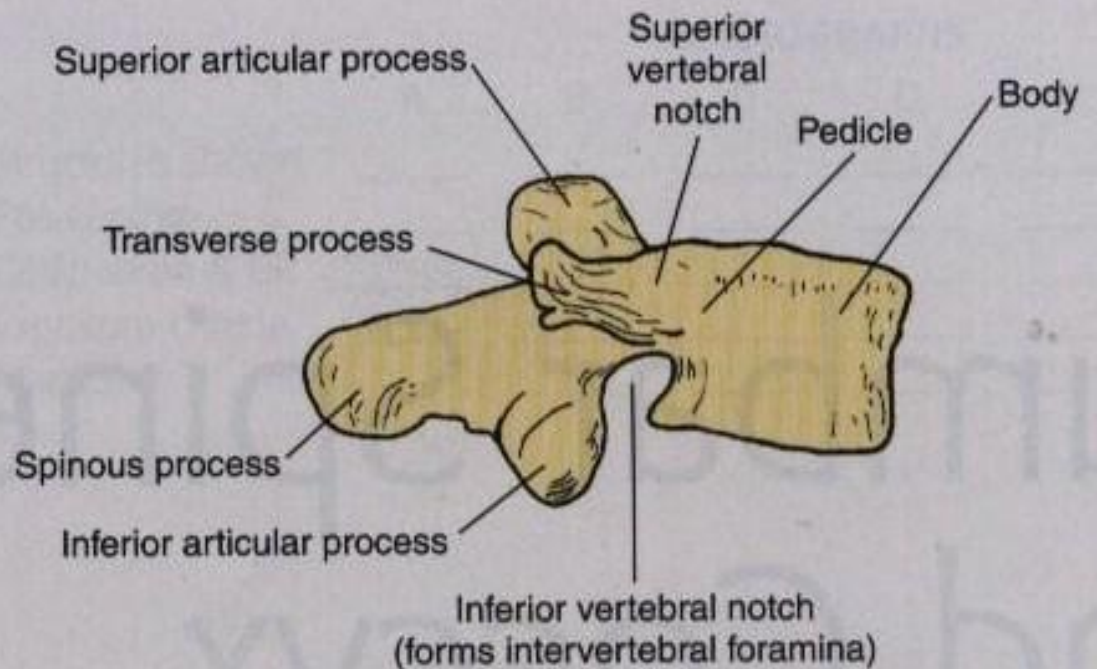

# AP Lumbar Spine

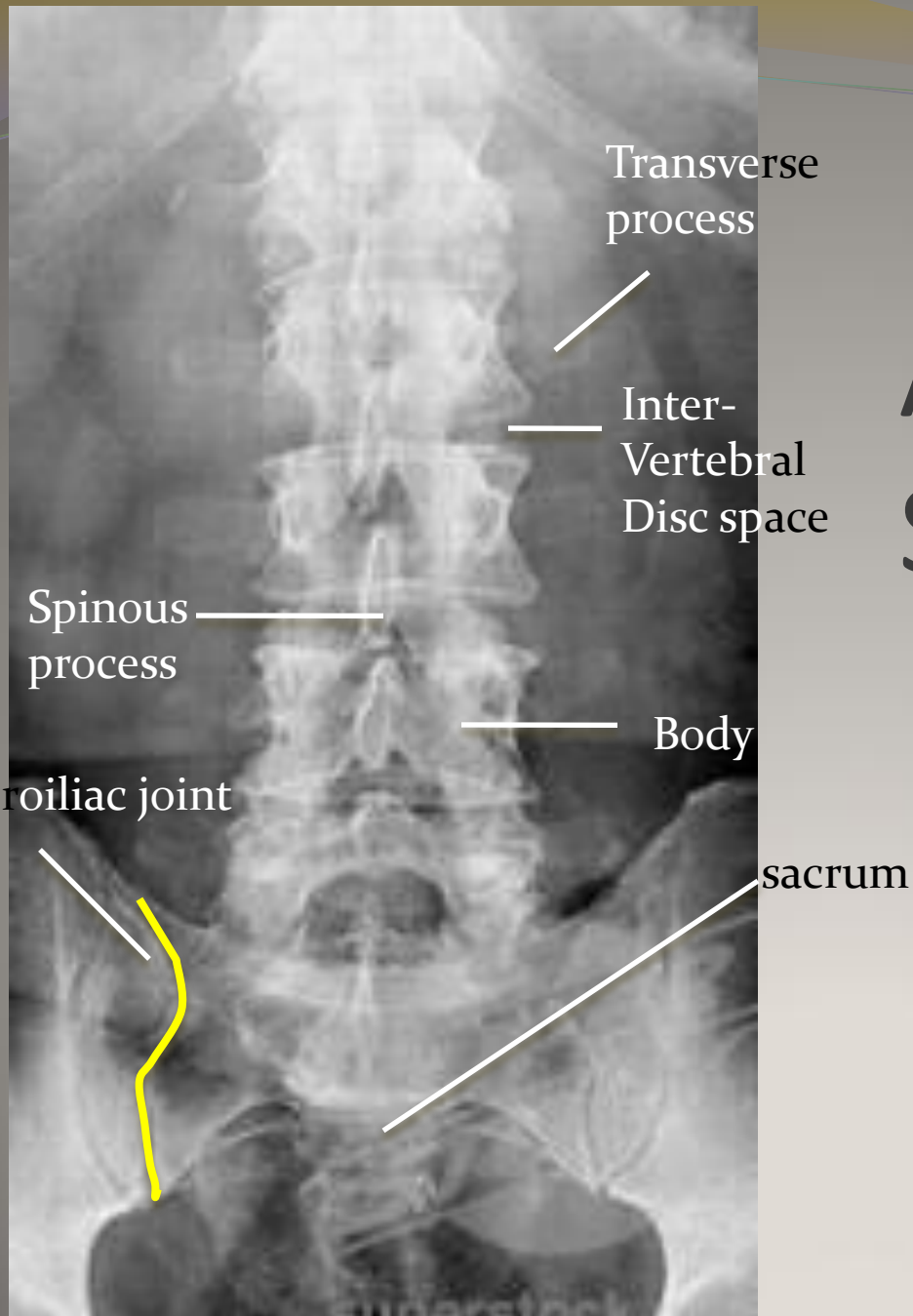

# Lumbosacral spine lateral



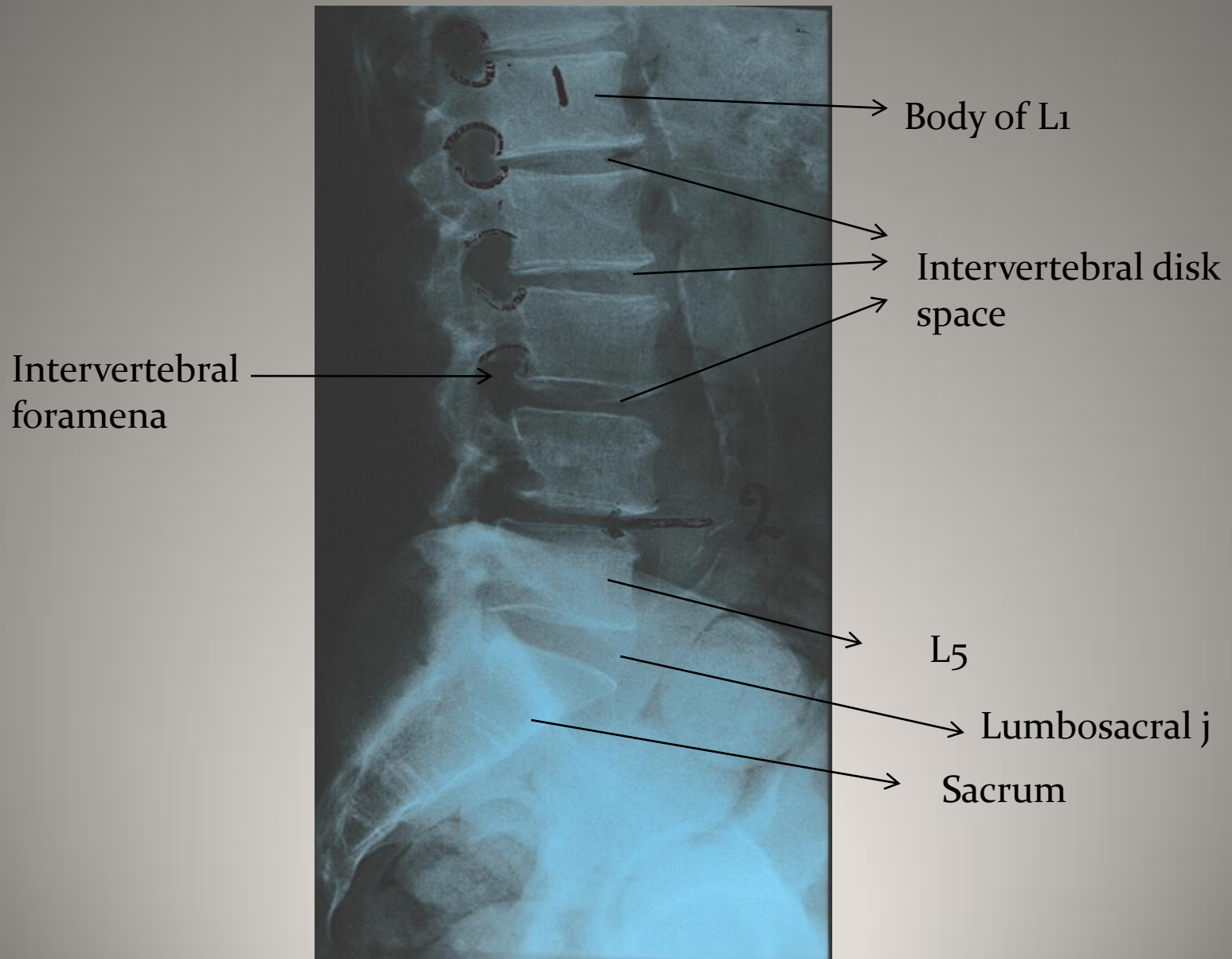

# Lumbar AP



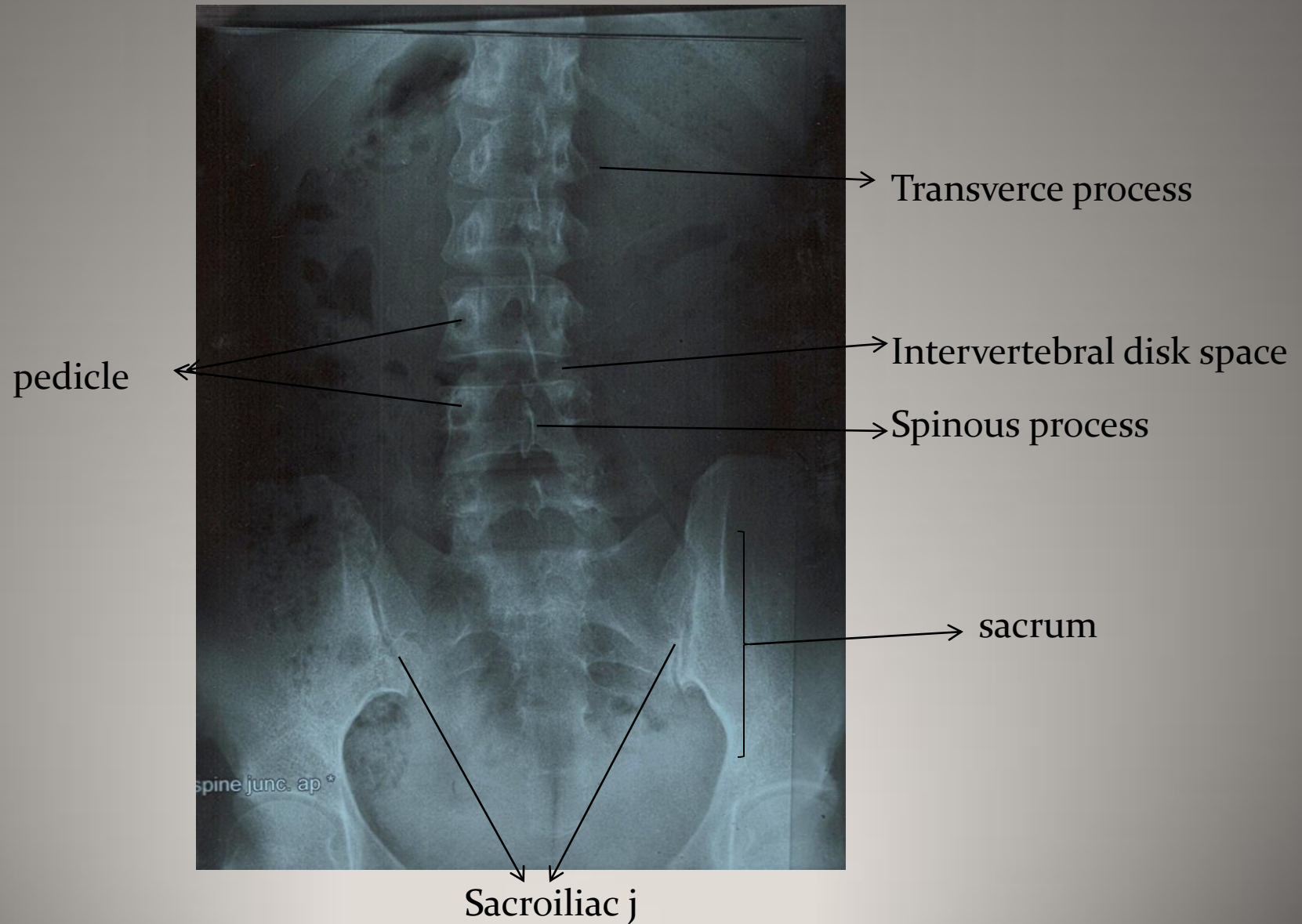

# AP Sacrum





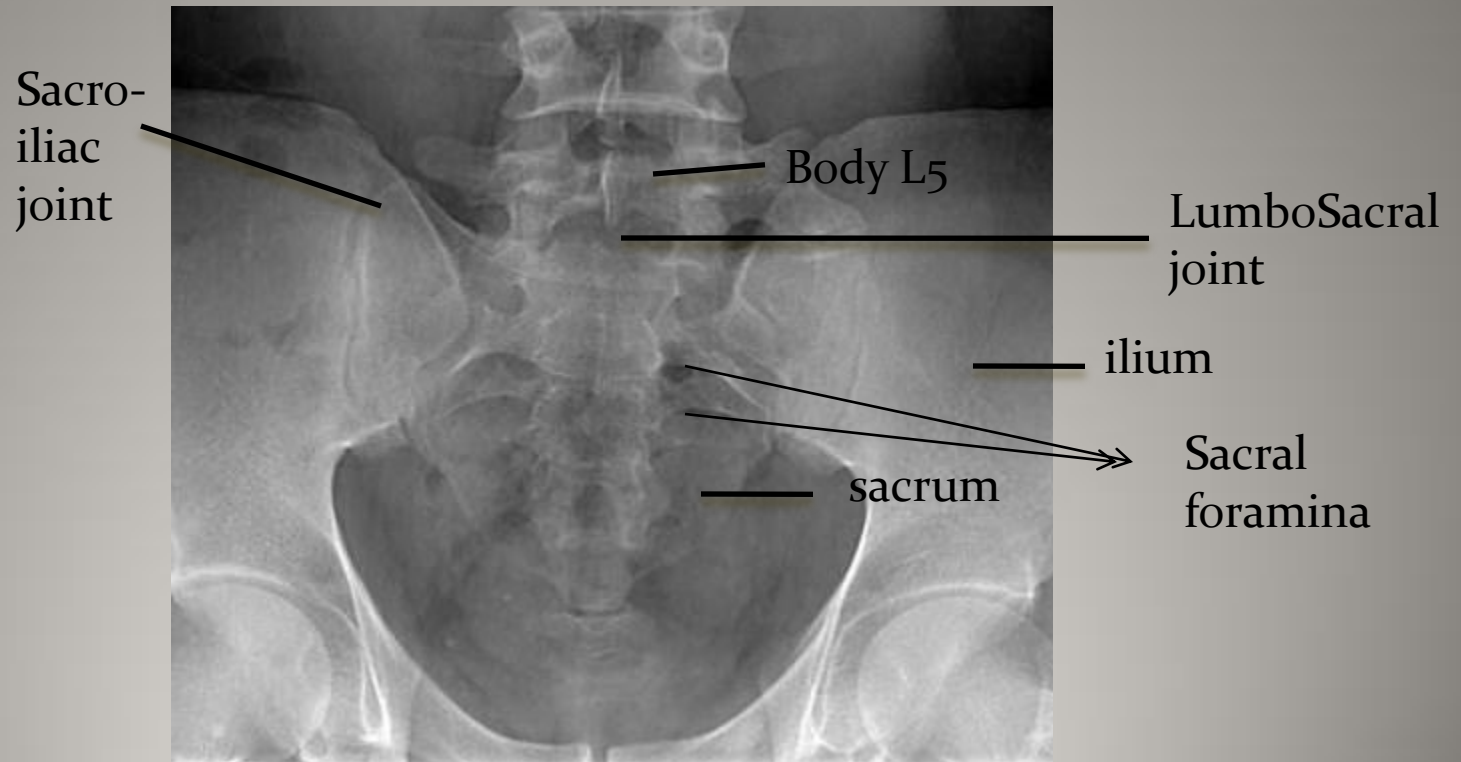

**THANK YOU**