



Spine

Spine

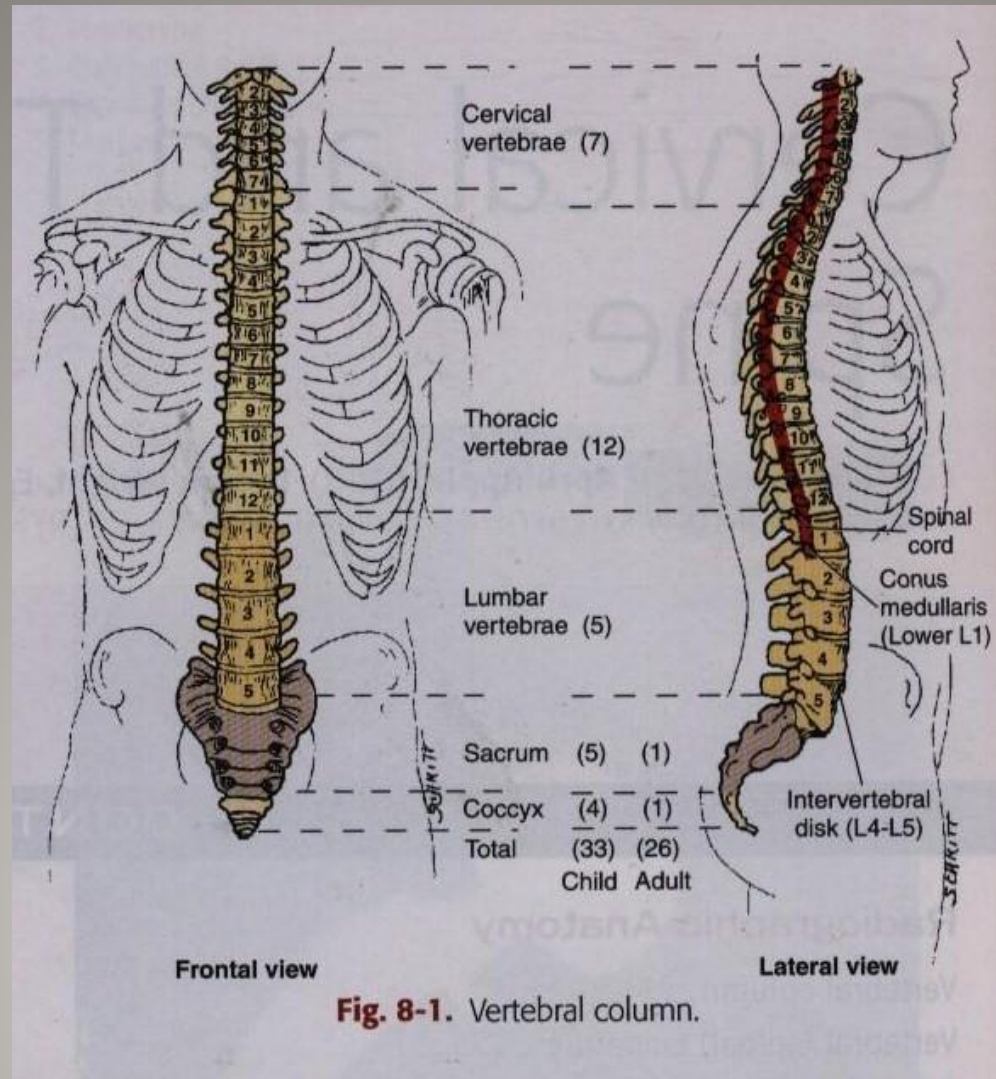

Fig. 8-1. Vertebral column.

Vertebral Column



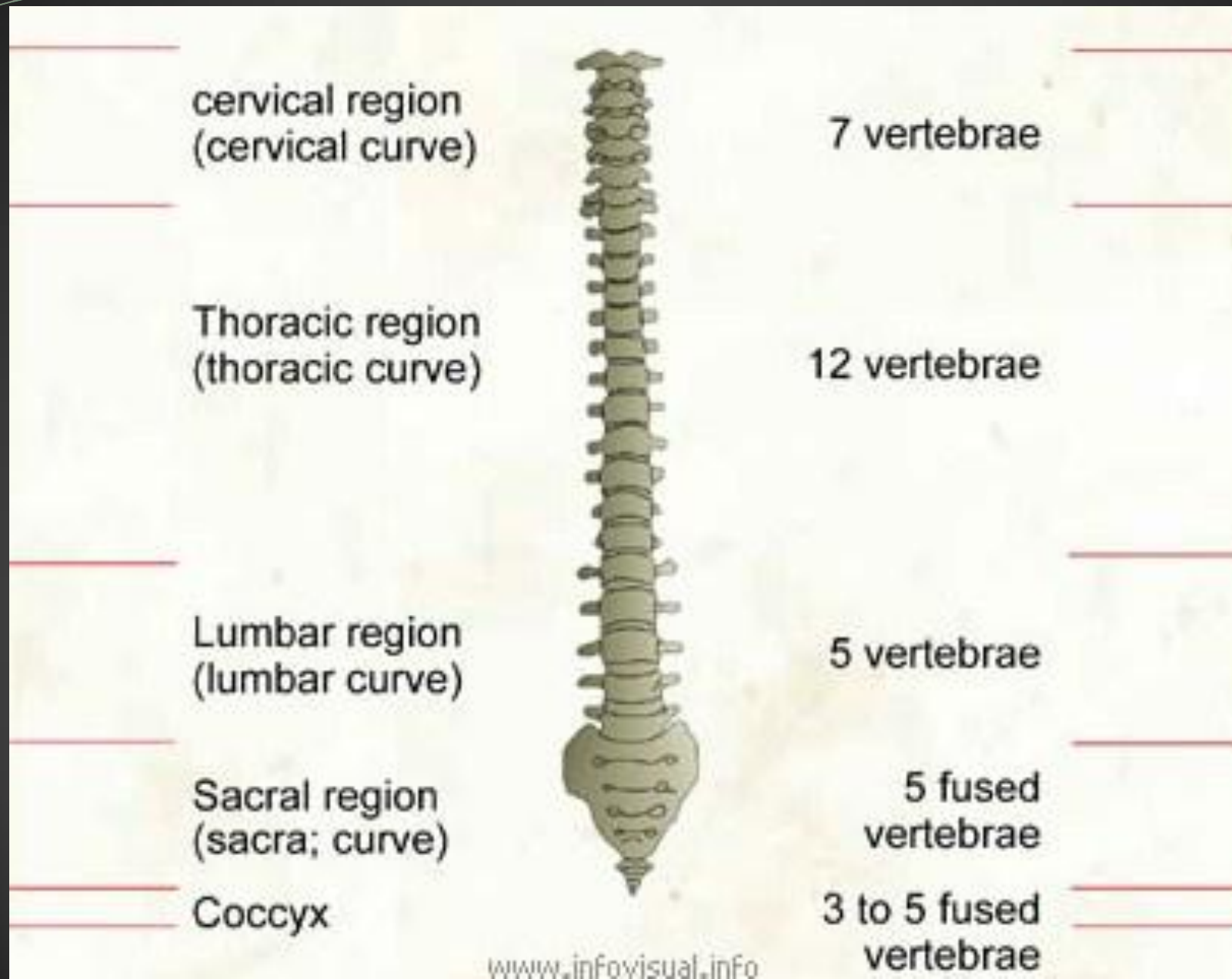

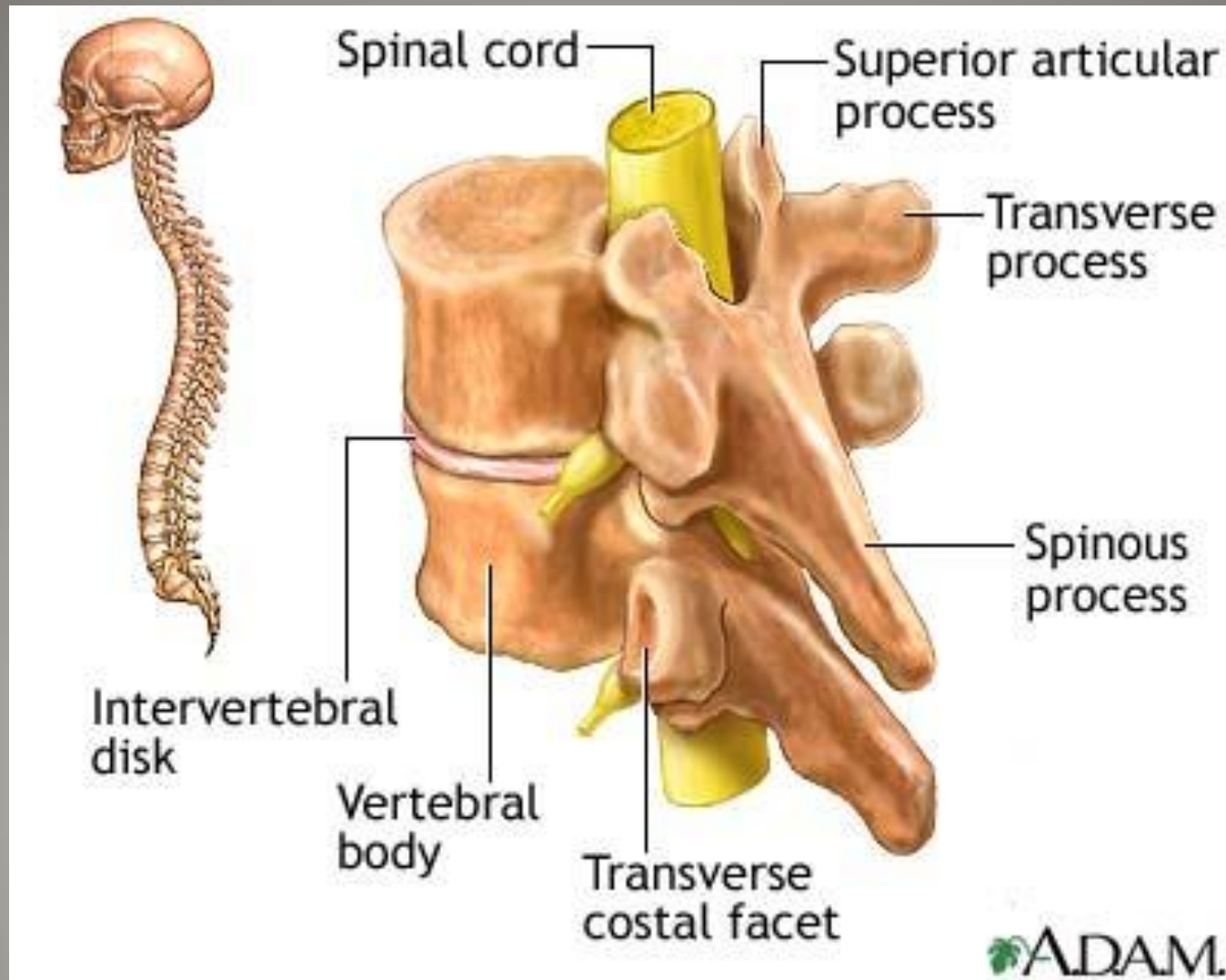

Typical Vertebra Anatomy

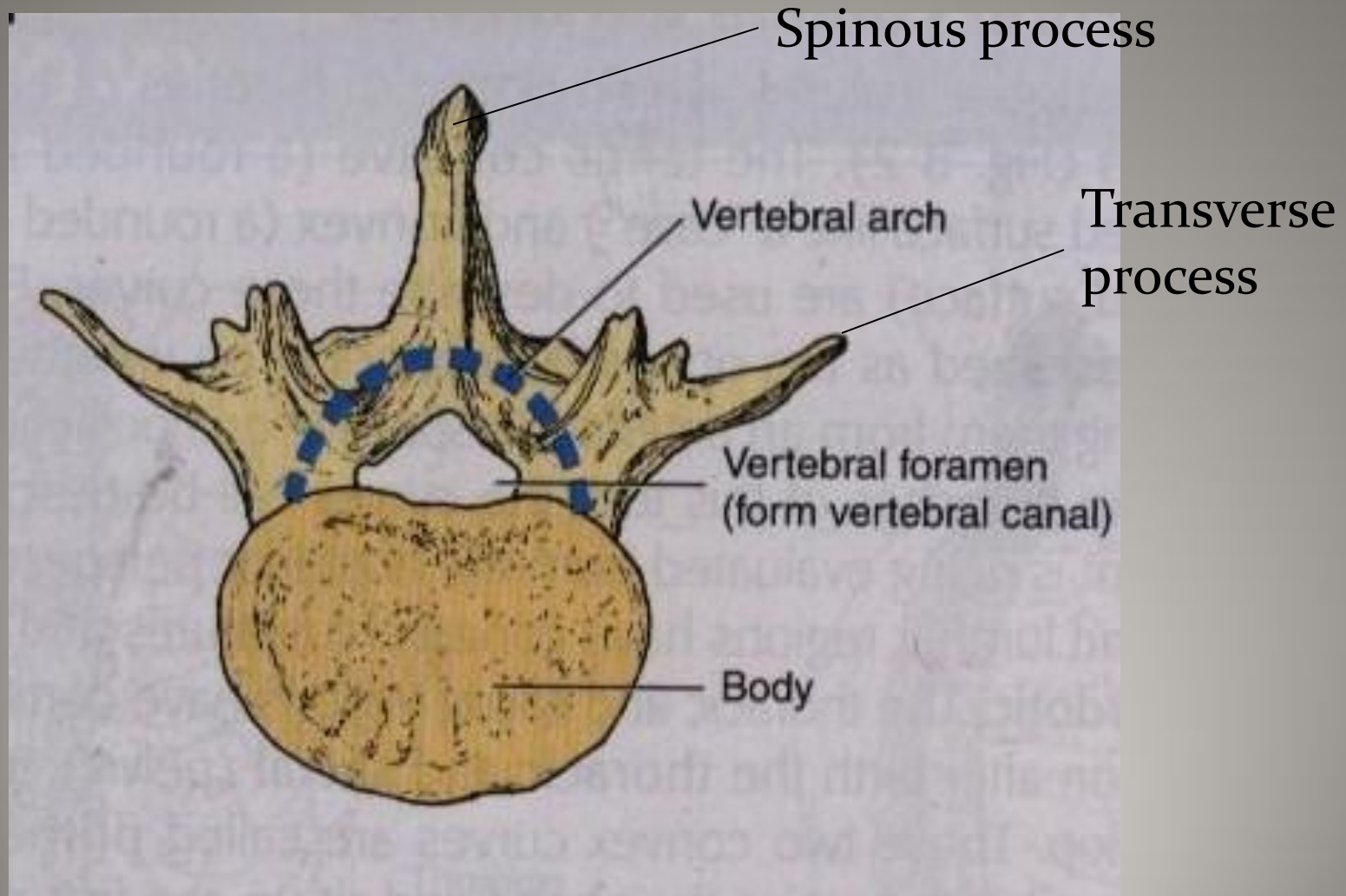

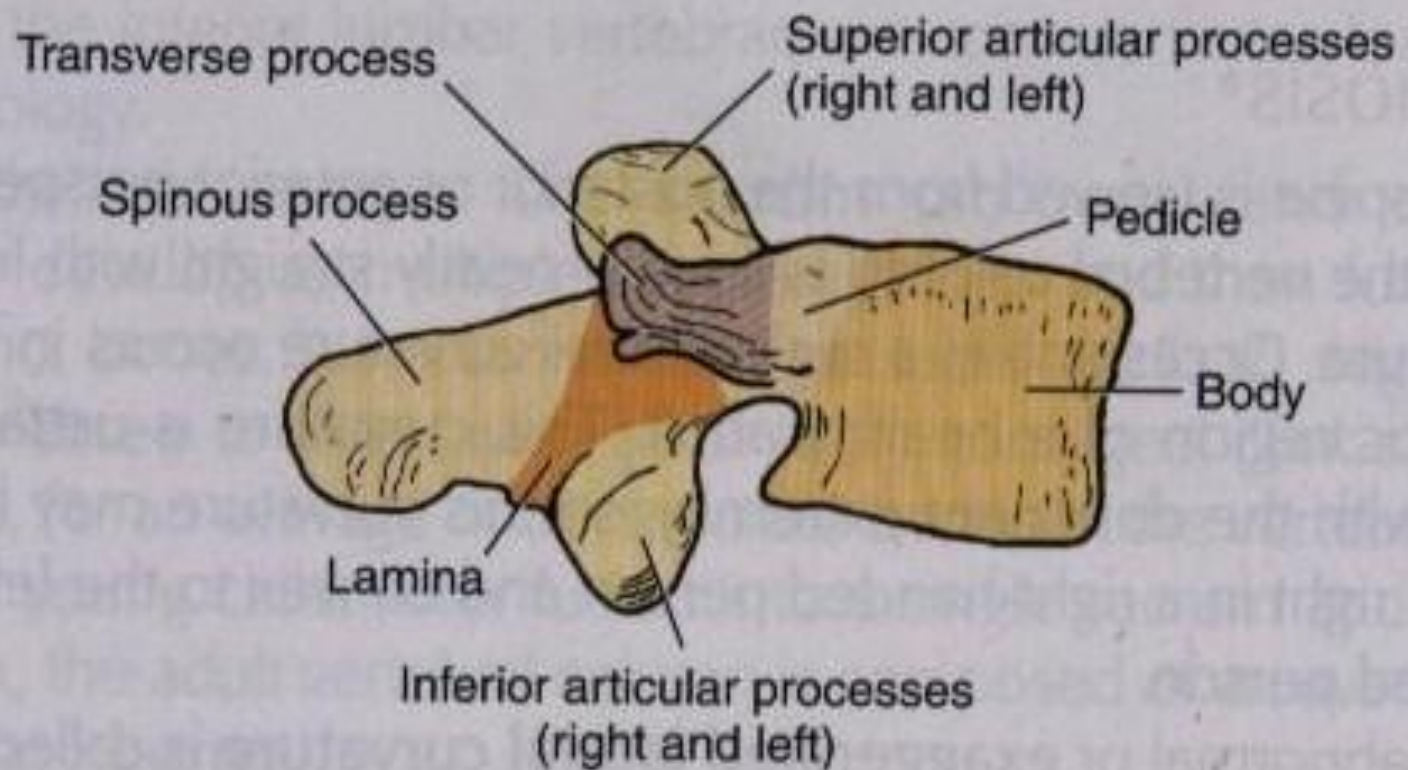

Cervical Vertebrae



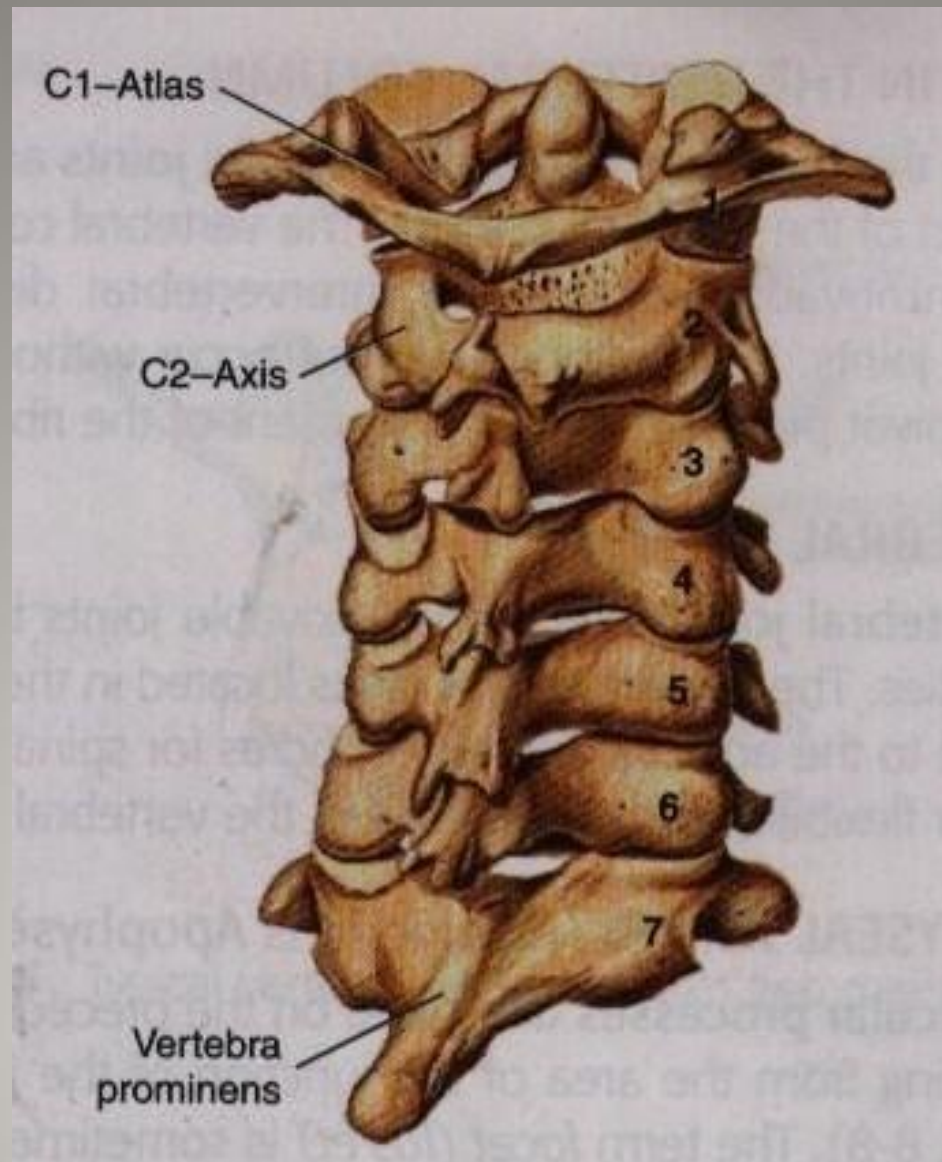

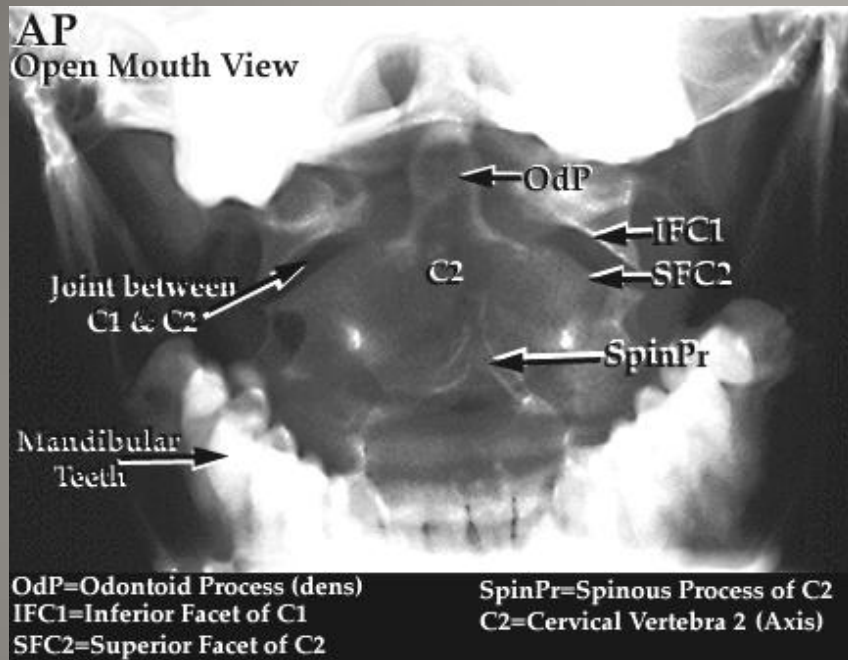

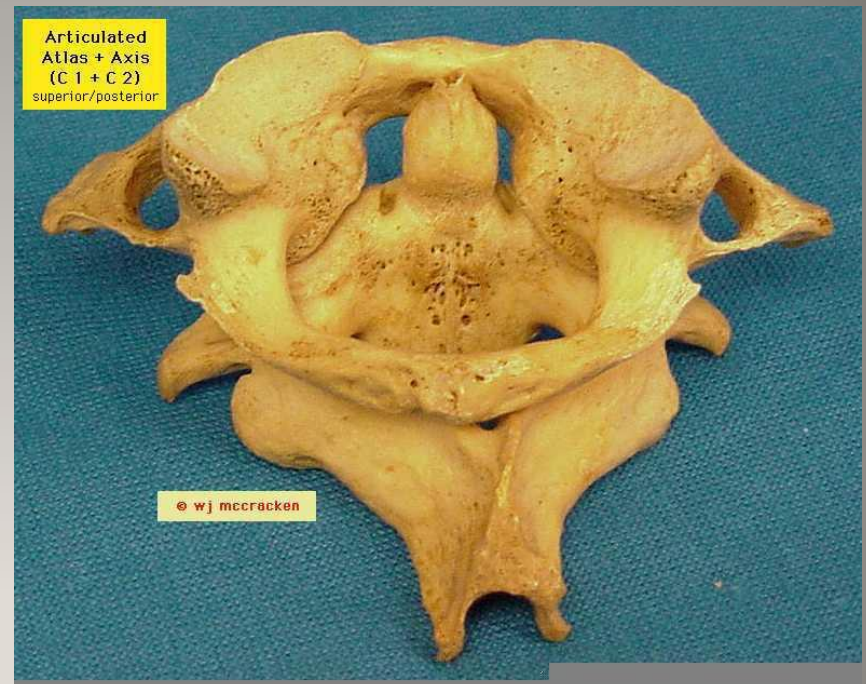

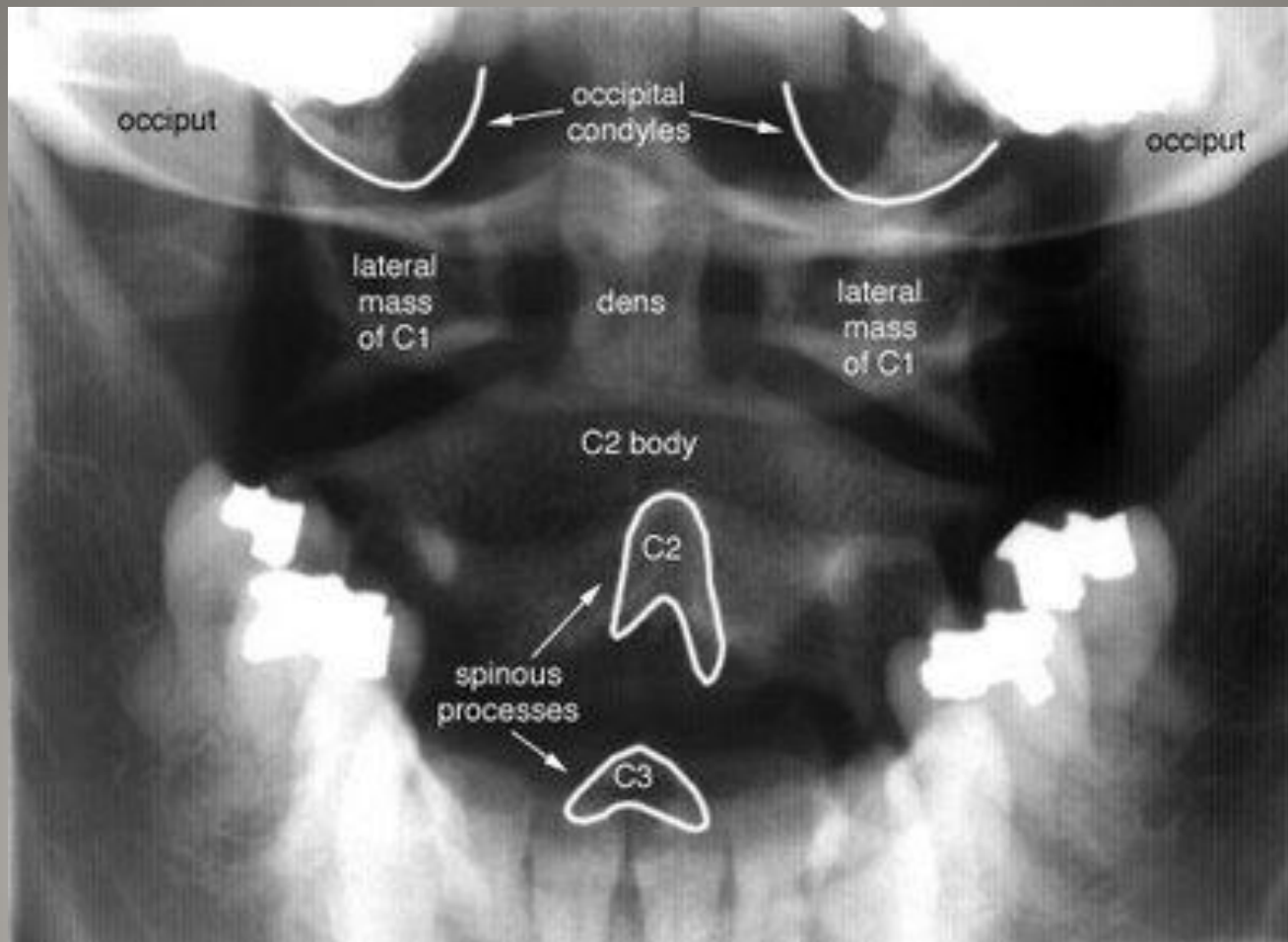

Cervical Spine (Anteroposterior)



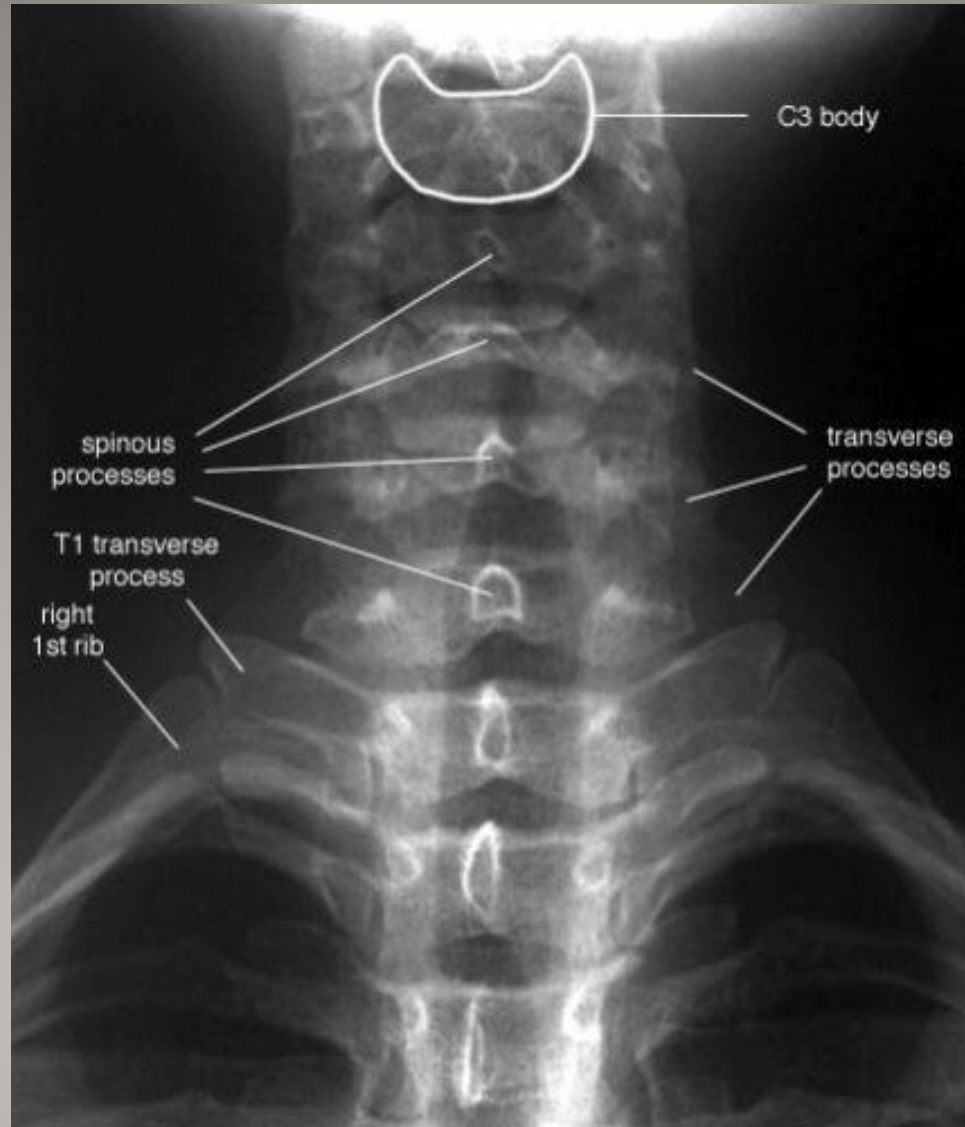

Cervical Spine (Lateral)



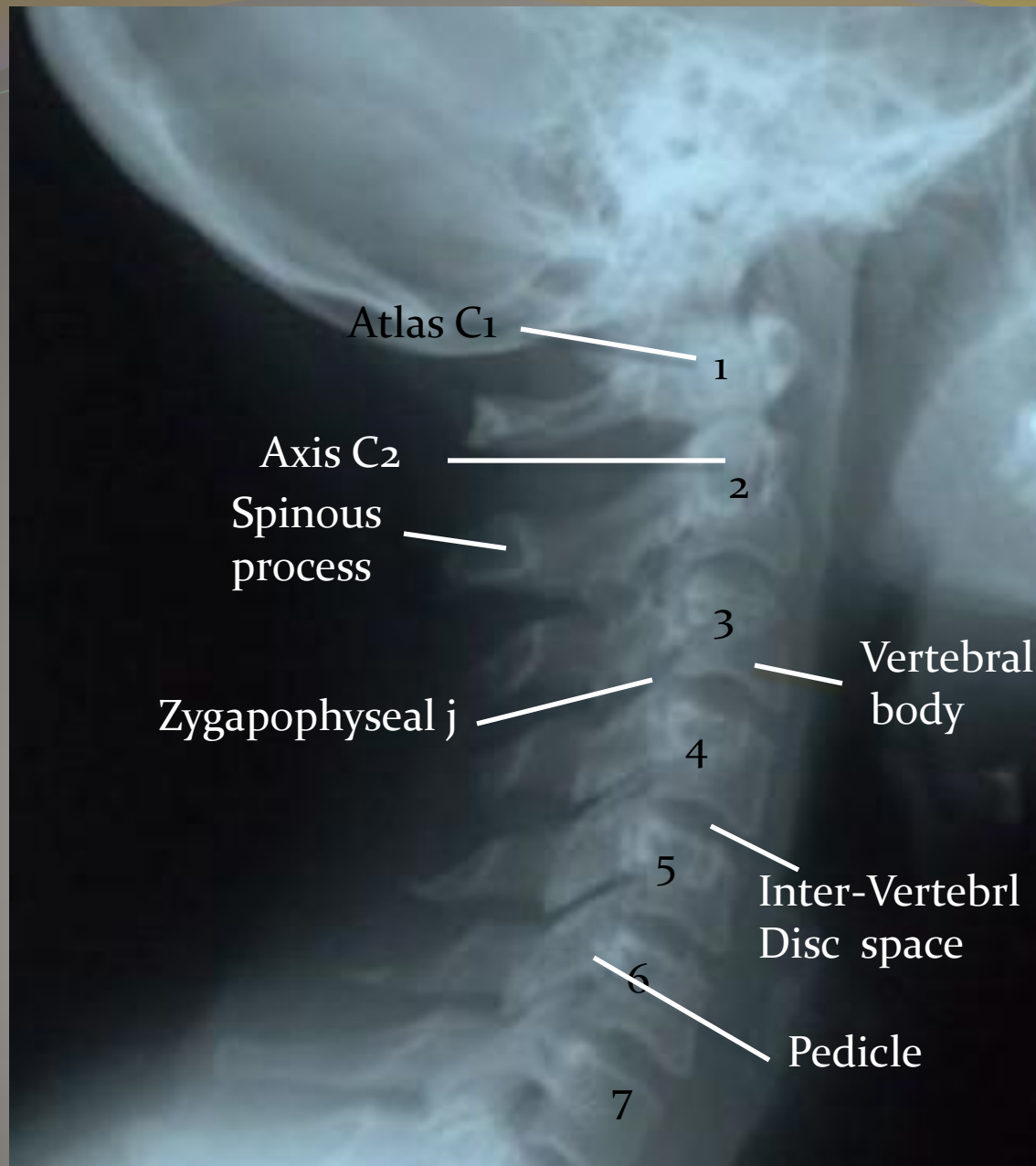

Thoracic Vertebrae

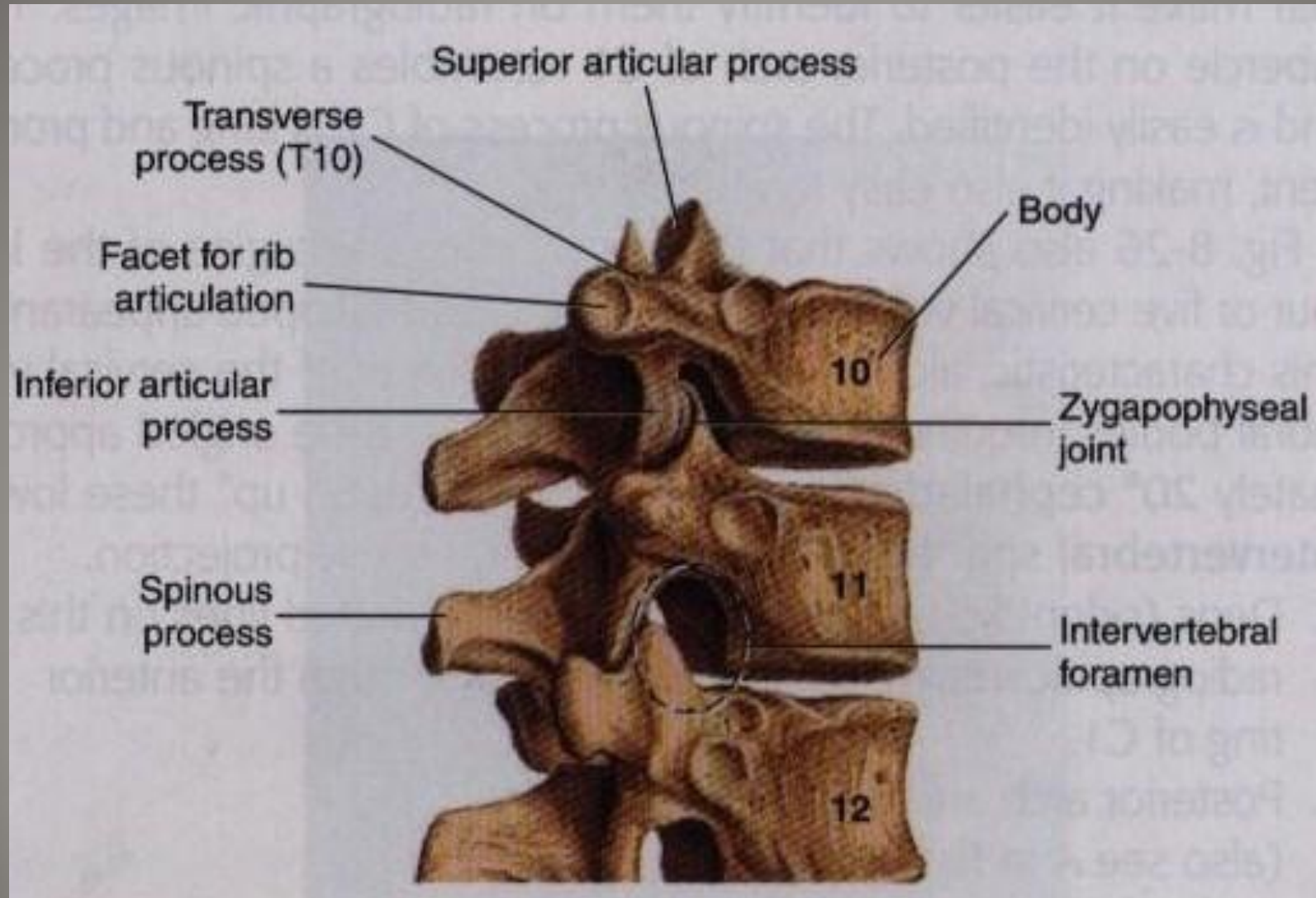

AP T SPINE

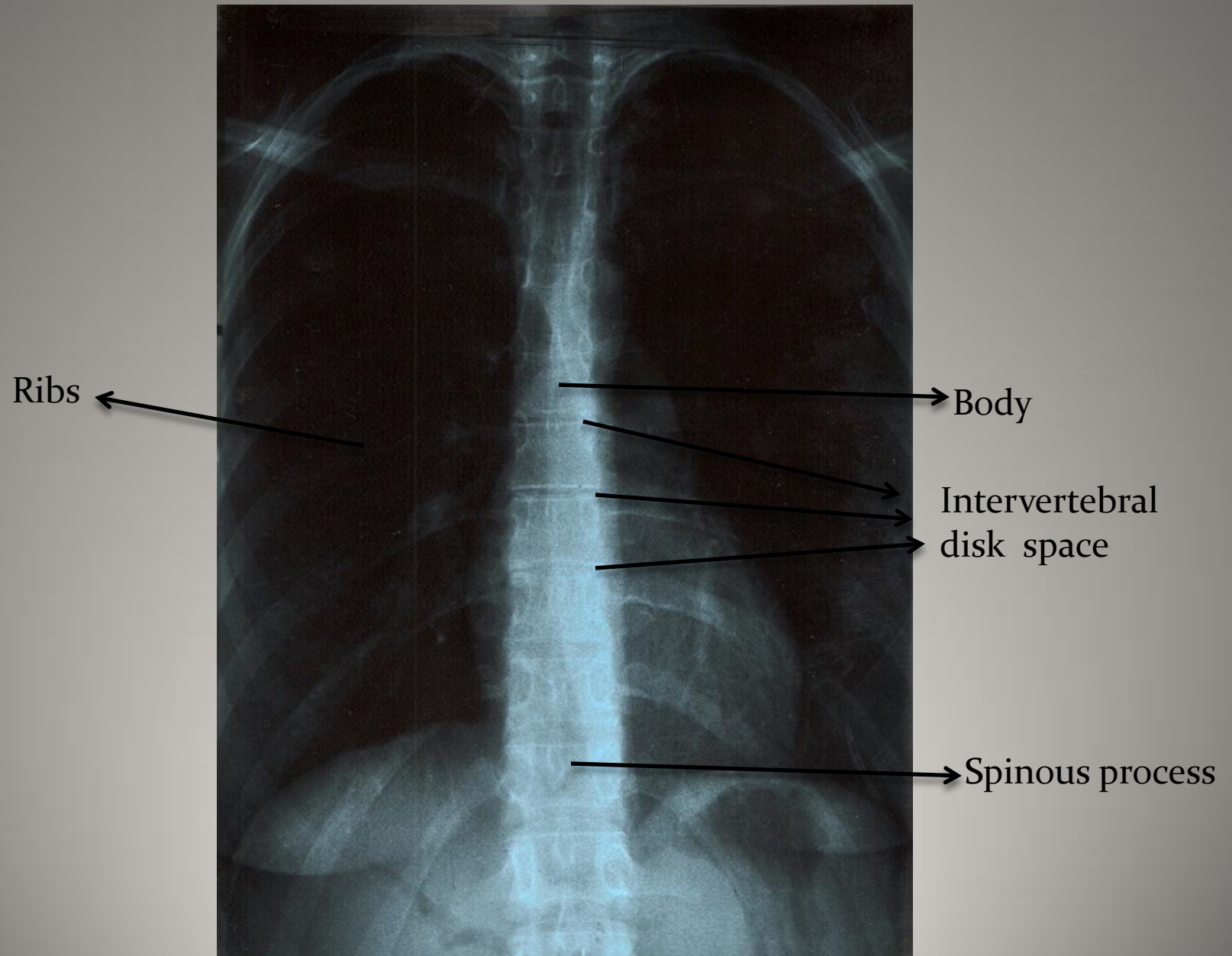

Lumbar Spine

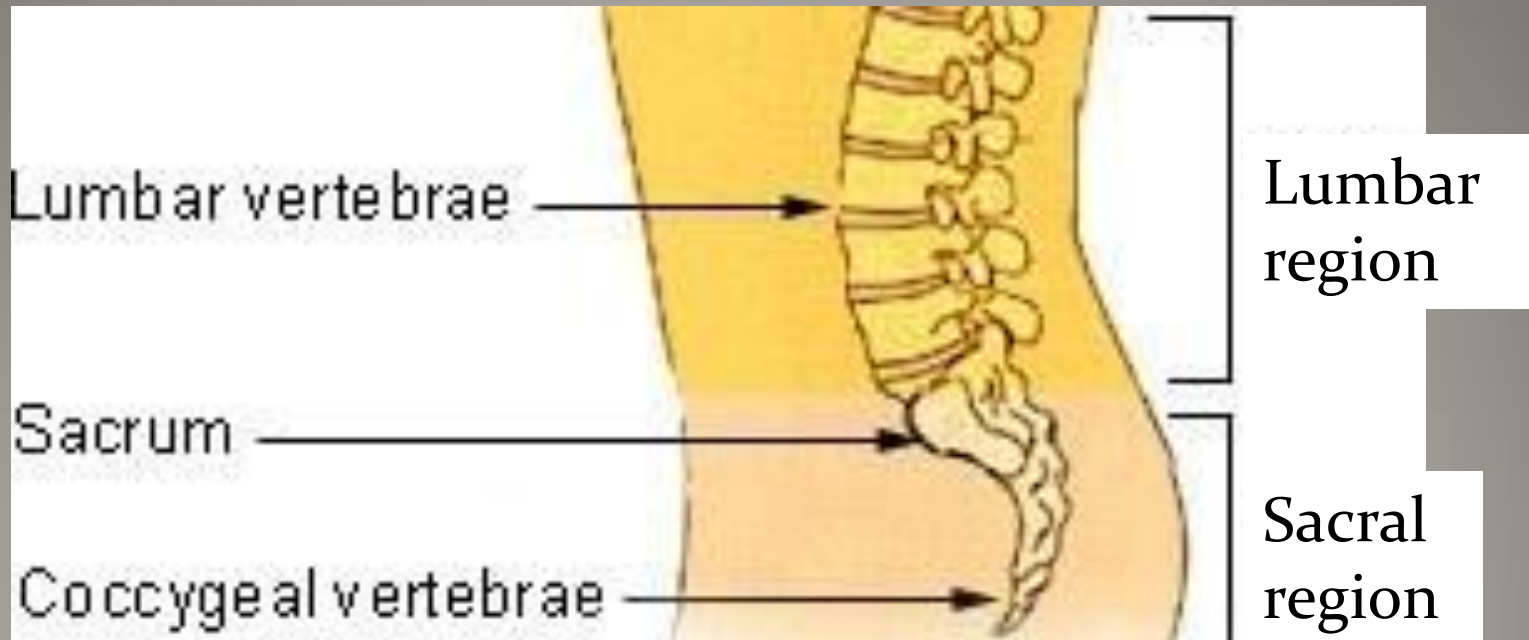

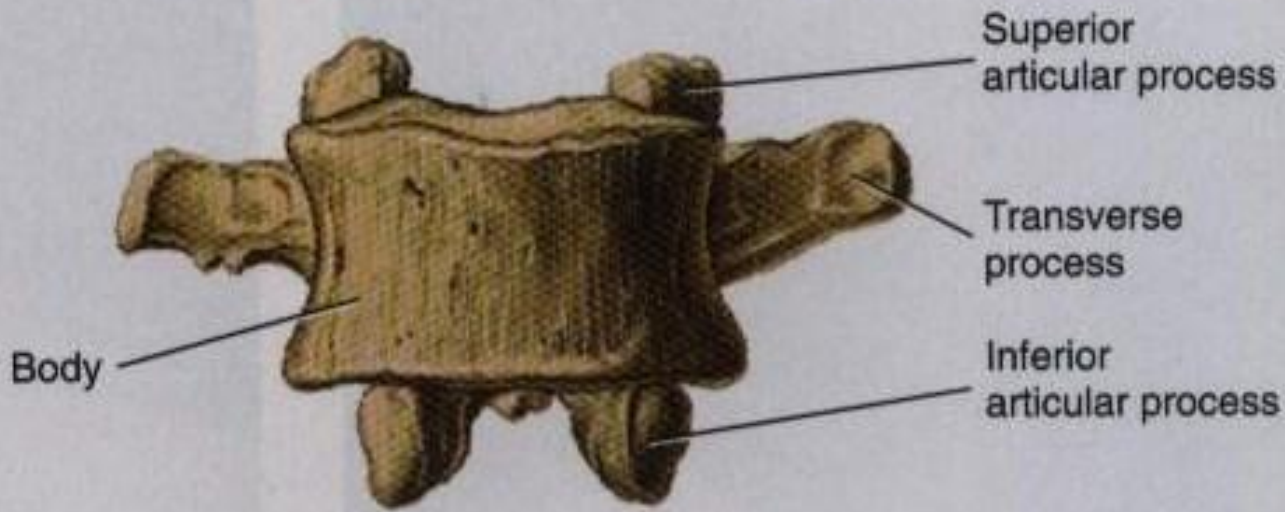

Anterior view



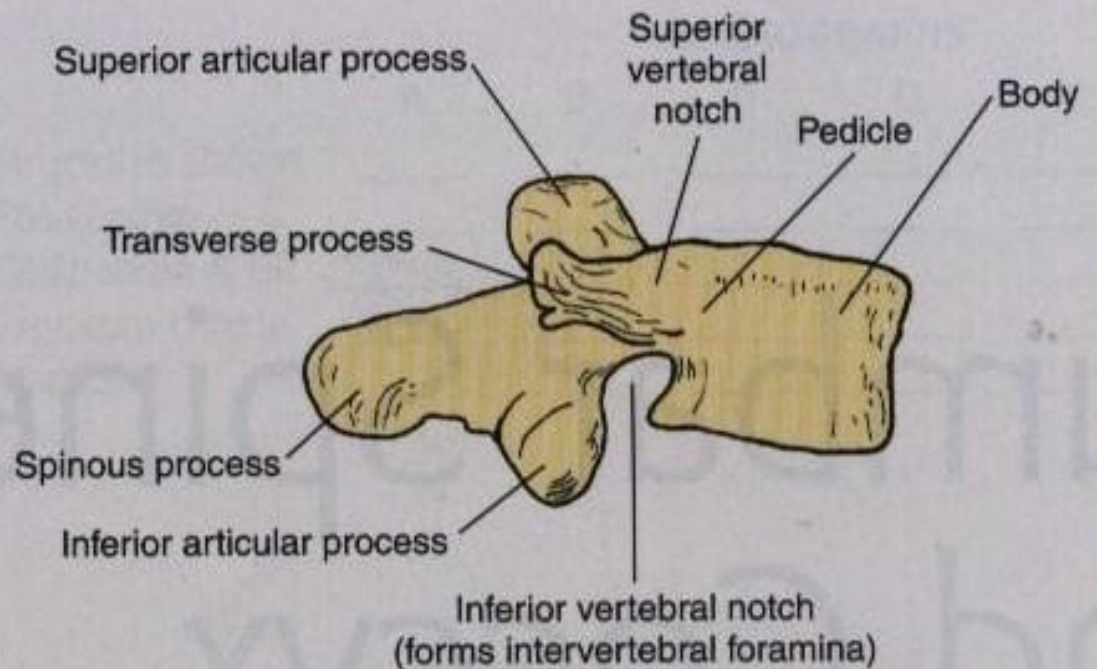

AP Lumbar Spine



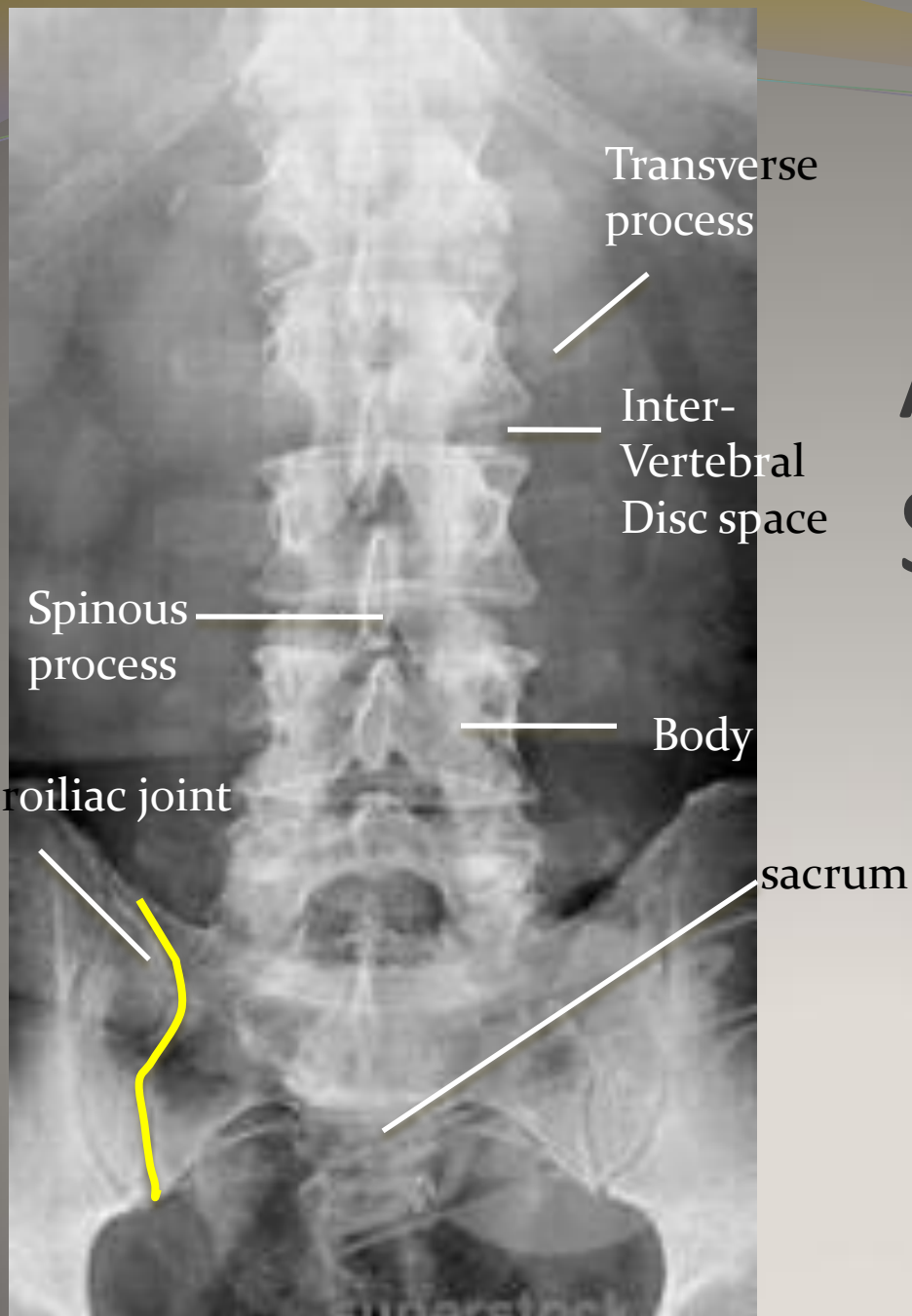

Lumbosacral spine lateral



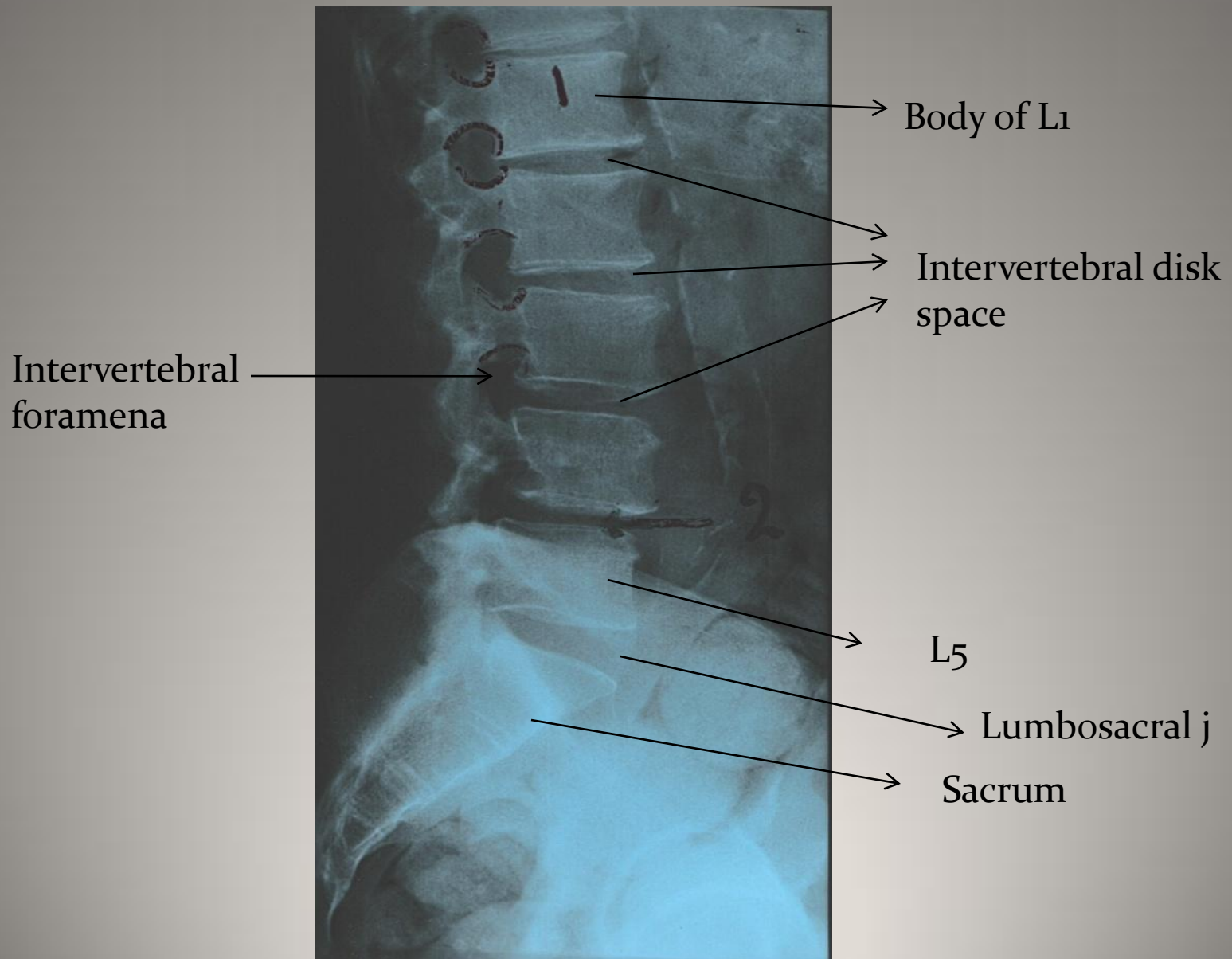

Lumbar AP



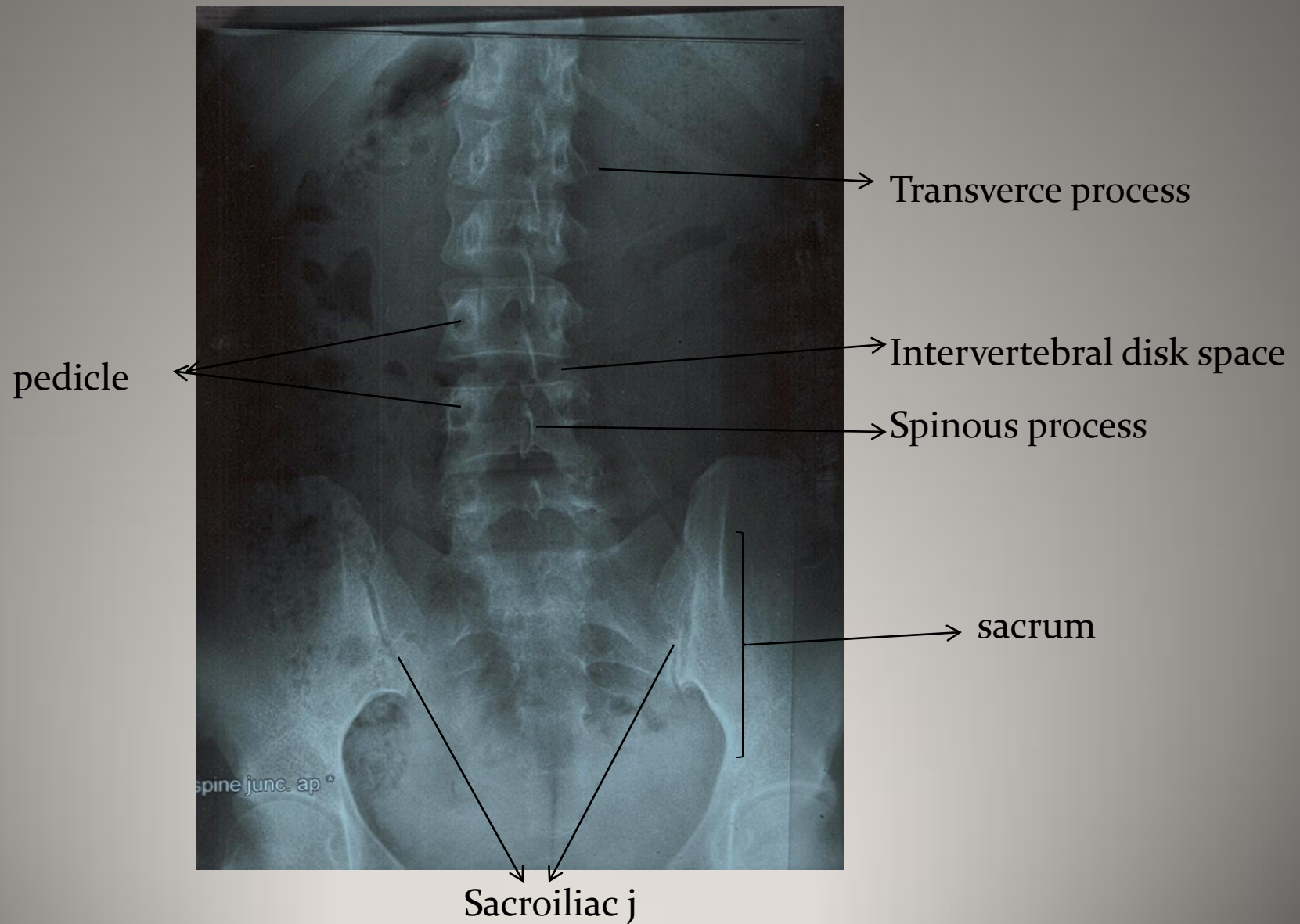

AP Sacrum





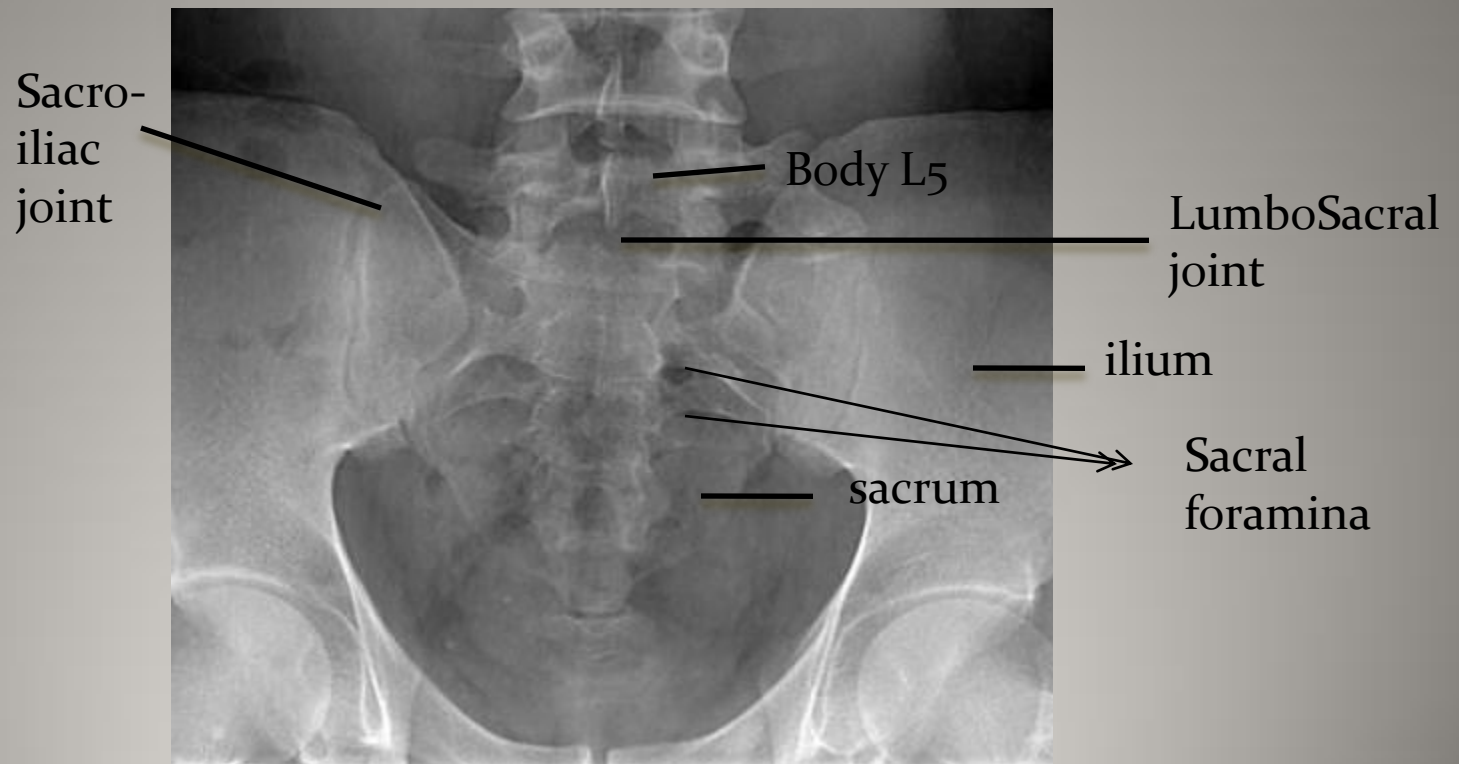

THANK YOU