## 4-Variation in content



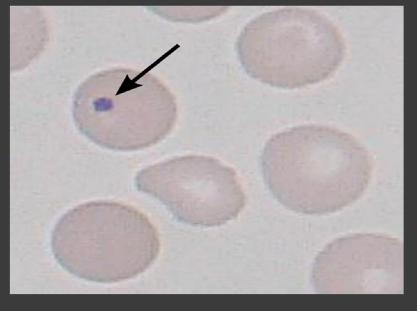

normally present In BM
abnormal in peripheral blood
e.g: thalasemia

DNA remnant
e.g:under developed spleen

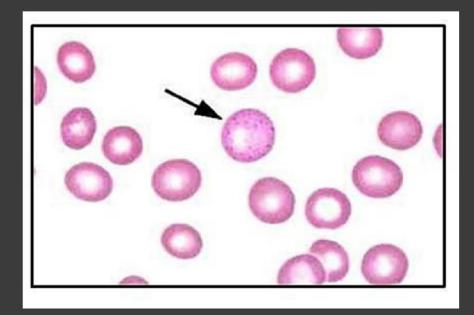

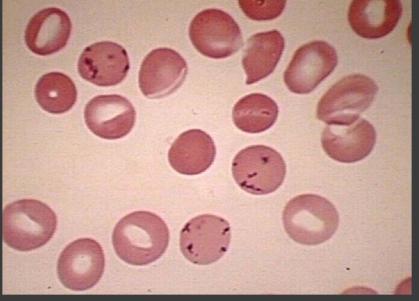

Basophilic stippling

denatured RNA

e.g:megaloblastic anaemia

Siderotic granules (Pappenheimer bodies)

contain iron due to Hb oxidization

they are purple in conventional staining but blue with perl's stain

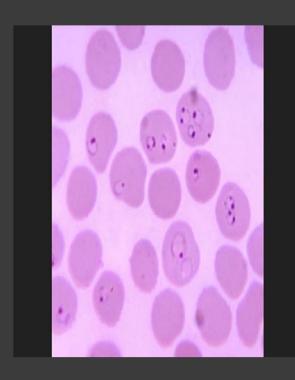

**Malarial parasite** inside RBC

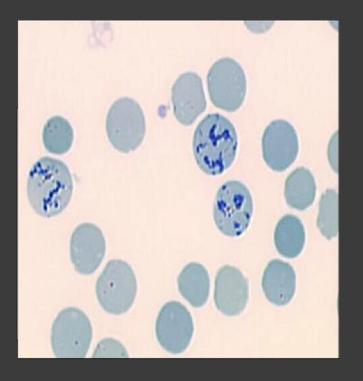

young RBC contain
ribosome and RNA
present in BM and blood
Stain by supravital staining
e.g:new methelene blue
Brilliant cresyl blue

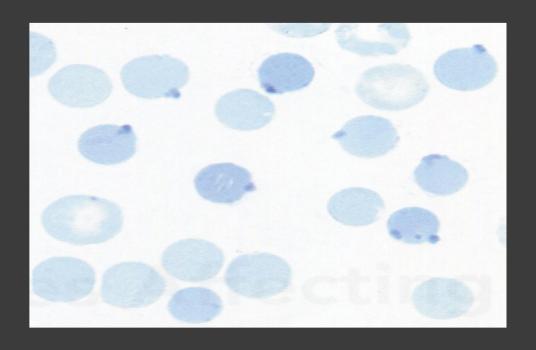

## **Heinz bodies**

Oxidized denatured Hb
Found in G6PD defficiency
Stain by supravital staining
e.g:new methelene blue
Brilliant cresyl blue